

# Formal Genetics of Humans: *Modes of Inheritance*

Dr. S Hosseini-Asl



# Autosomal dominant (AD)



- **a**: Wild type (Wt) allele
- **A**: Mutant allele

- **aa**: Normal phenotype
- **Aa**: Affected (heterozygous)
- **AA**: Affected (homozygous)

- Frequency:  
 $f(aa) > f(AA) + f(Aa)$   
 $f(Aa) > f(AA)$



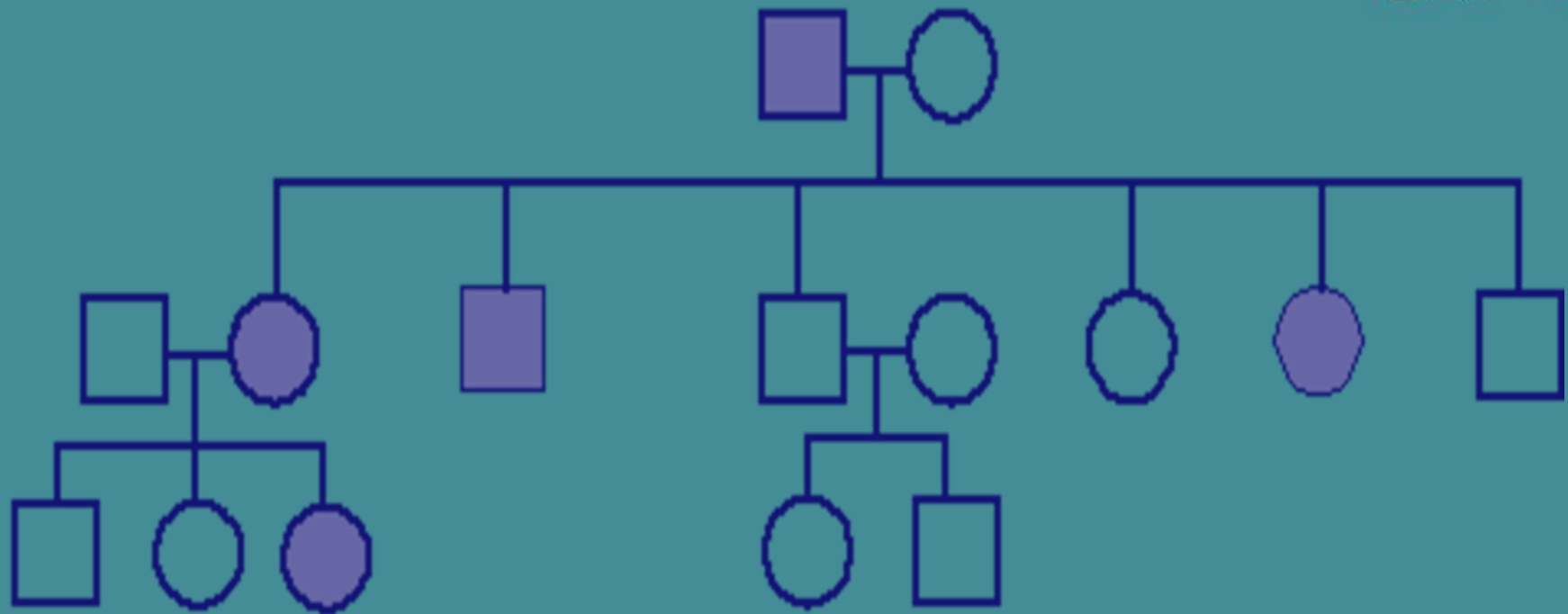

**Inheritance of an Autosomal Dominant Trait  
(Example: Huntington's Disease)**

# Autosomal dominant



$AA \times AA \rightarrow AA$  (all)

$AA \times Aa \rightarrow AA : Aa$

$Aa \times Aa \rightarrow AA : Aa : Aa : aa$

$AA \leftarrow (AA \times AA) \text{ or } (AA \times Aa) \text{ or } (Aa \times Aa)$

$Aa \leftarrow (AA \times Aa) \text{ or } (Aa \times Aa) \text{ or } (AA \times aa) \text{ or } (Aa \times aa)$

# Achondroplasia



- A skeletal disorder of short-limbed dwarfism and large head size.



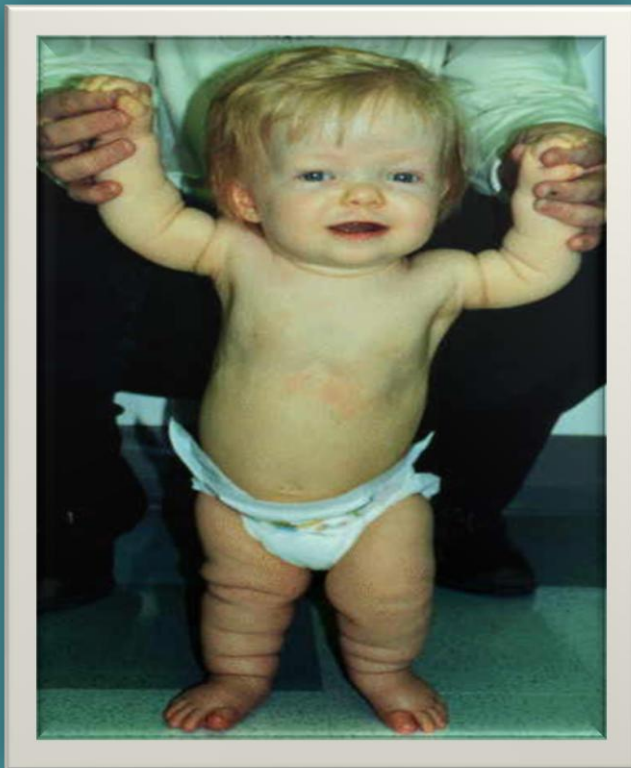

# Achondroplasia



272



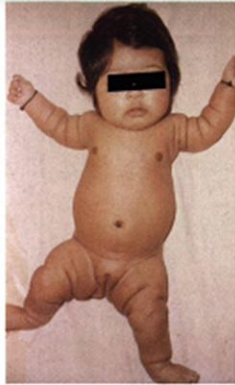

273



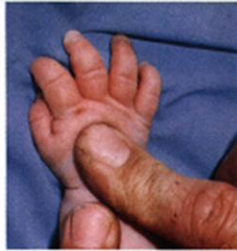

275



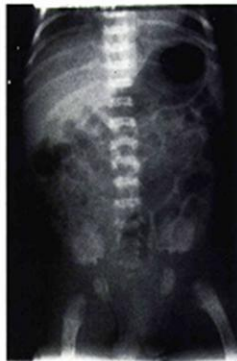

274



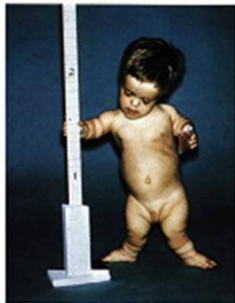

276



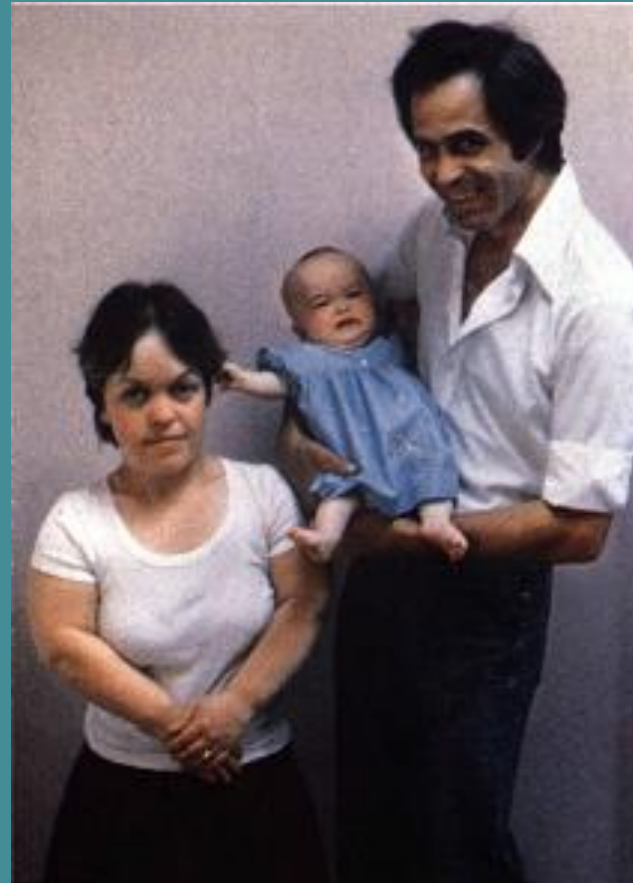

## 272-276 Achondroplasia.

*Note:* Photo – short stature, large head, prominent forehead, mid-face hypoplasia, genu varum, 'trident' hands and lumbar lordosis.

*X-rays:* Decreasing interpeduncular distance from thoracic to lumbar spine, short round iliac crests, narrow sacro-sciatic notches, horizontal acetabular roof and oval translucency of proximal femora.

*Inheritance:* Autosomal dominant, about 70-80% of cases are new mutations.



# Huntington disease (HD)

- A neurodegenerative disease characterized by progressive dementia and abnormal movements.



- ( Same clinical expression in both homozygotes and heterozygotes )

# Huntington disease (HD)



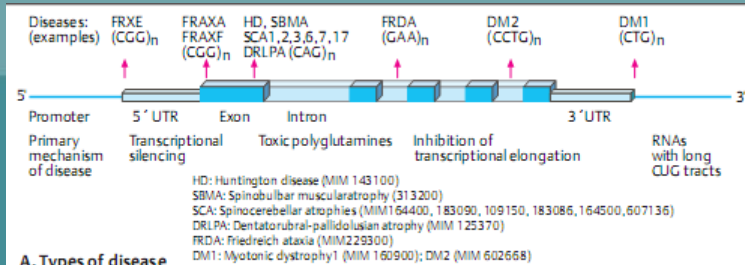

## A. Types of disease

Severe progressive disease of the central nervous system  
 Loss of motor and intellectual functions  
 Onset age 25-60  
 Autosomal dominant  
 CAG repeat size increased  
 Predictive diagnosis possible, but problematic

### 1. Main manifestations



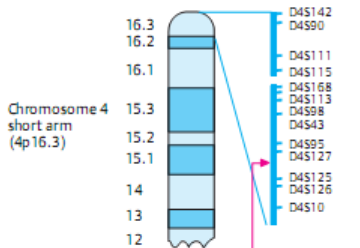

### 2. Localization of the gene

Affected individuals 1, 2, and 4 have expanded CAG repeats

Expanded (CAG)<sub>n</sub> repeats in Huntington disease (n = 40-250)

Normal (CAG)<sub>n</sub> repeats (n = 5-35)

### 3. Diagnostic test

## B. Huntington disease

Muscle weakness  
 Myotonia, mask-like face  
 Cataract, alopecia  
 Variable expression  
 Autosomal dominant  
 CTG repeat increased



### 1. Main manifestations

### 2. Phenotype



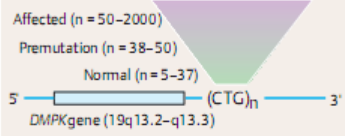

### 3. Expanded CTG repeat in Myotonic Dystrophy

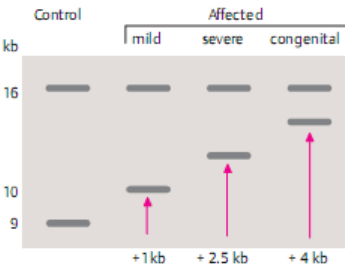

Diagram of a Southern blot at gene locus D19S95 (probe pBB0.7)

### 4. Correlation with degree of severity

## C. Myotonic dystrophy

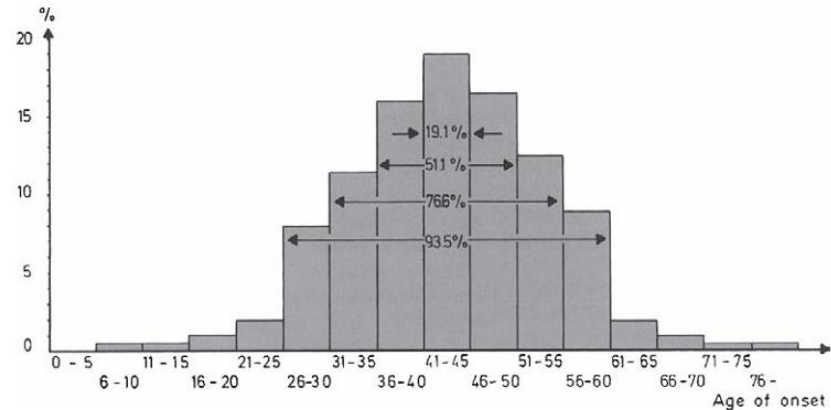

Fig. 5.4 Distribution of ages at onset in 802 cases of Huntington's disease. From Wendt and Drohm [88]





# Some Disorders with AD inheritance

77



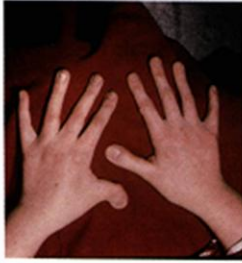

78



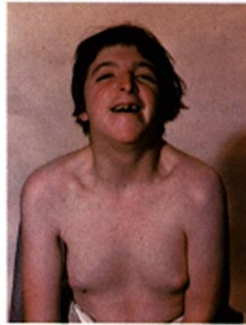

79



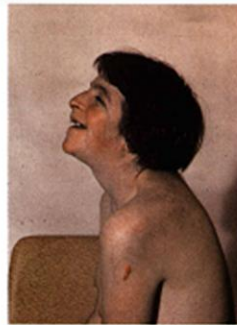

80



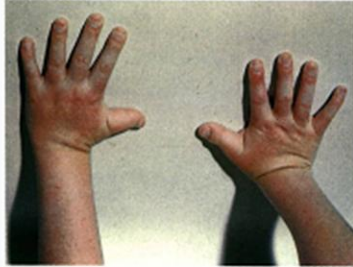

81



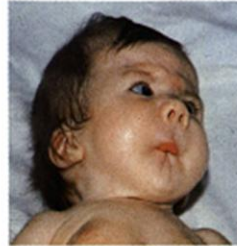

82



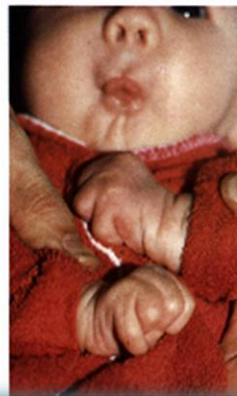

# 81 and 82 Freeman-Sheldon syndrome.

*Note:* Full forehead, blepharophimosis, hypoplastic alae, long philtrum, small mouth with puckered lips, H-shaped depression below lower lip. Ulnar deviated fingers with contractures ('Windmill vane'), talipes equinovarus with contractures of toes and vertical talus.

*Other features:* Kyphoscoliosis.

*Inheritance:* Mostly autosomal dominant. Occasional autosomal recessive pedigrees described.





**100 and 101 Ectrodactyly, ectodermal dysplasia and clefting (EEC) syndrome.**

*Note:* Repaired cleft lip, sparse, dry hair and split hand with partial syndactyly.

*Other features:* Small or missing teeth.

*Inheritance:* Autosomal dominant.

**100**



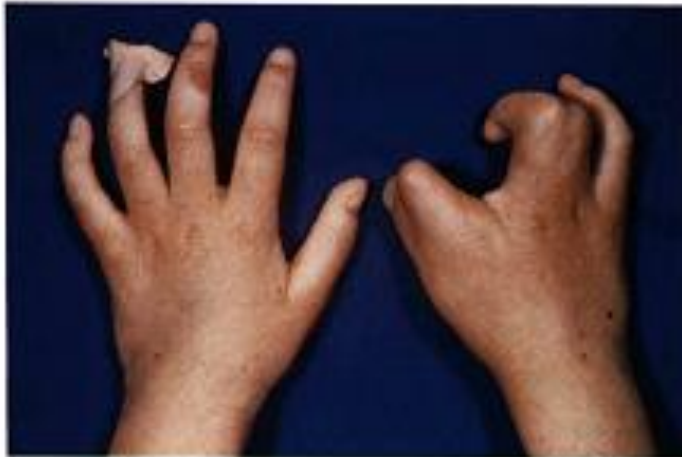

**101**



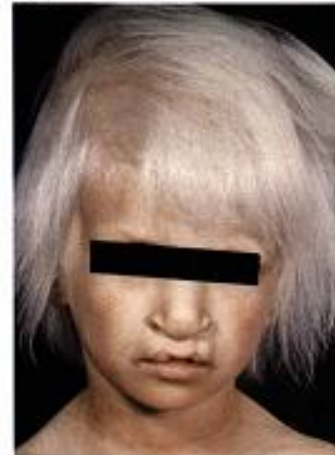

# Familial Hypercholesterolemia (FH)



- Premature coronary heart disease
- Mutation in LDL receptor gene



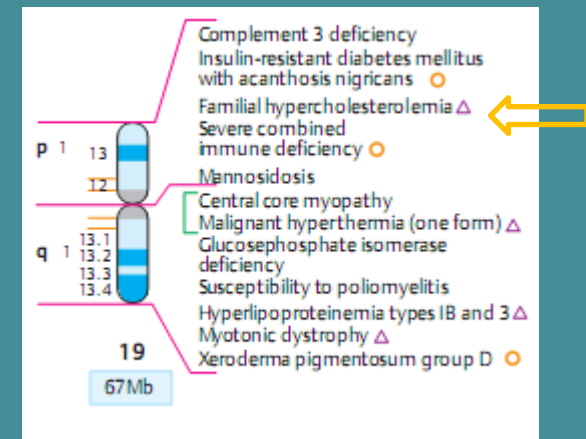

# FH

- Low-density lipoprotein (LDL) and cholesterol elevated in blood plasma
- Premature arteriosclerosis
- Xanthoma in skin and tendons
- Decreased life expectancy
- Autosomal dominant
- Mutation in LDL receptor gene

## 1. General features



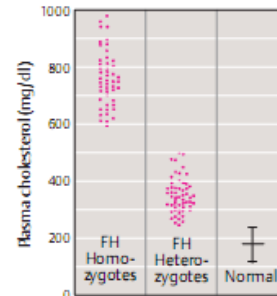

## 2. Hypercholesterolemia



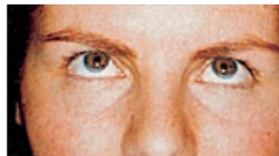

## 3. Arcus lipoides

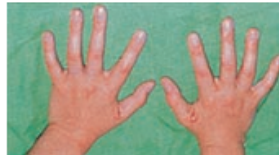

## 4. Xanthoma formation

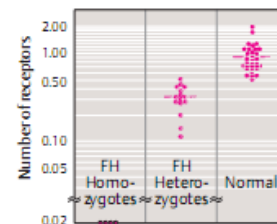

## 5. LDL receptors decreased

### A. Familial hypercholesterolemia



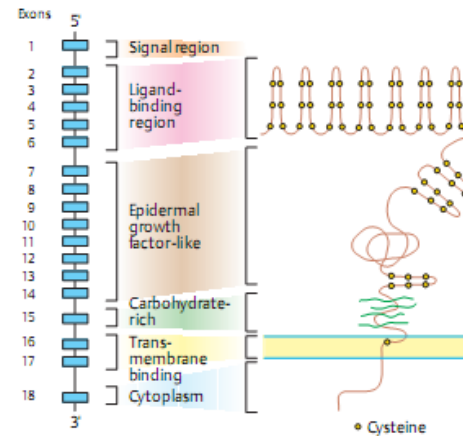

### B. LDL receptor



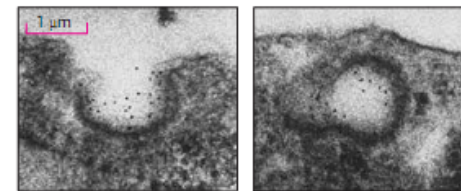

### C. Receptor-mediated endocytosis of LDL

Electron micrographs of fibroblasts in culture that have taken up LDL molecules (black dots, made visible by binding to ferritin).

### D. Homology with other proteins





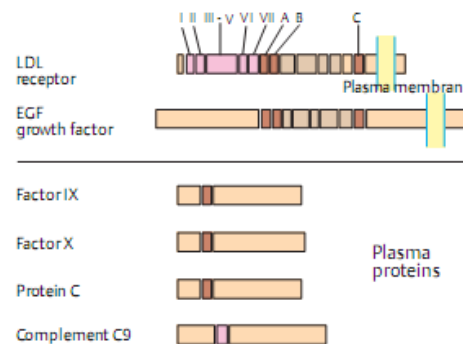

# Autosomal recessive (AR)

- **A**: Wt
- **a**: M
- **AA**: Normal phenotype
- **Aa**: Normal (carrier)
- **aa**: Affected
- Frequency:
  - $f(aa) < f(AA) + f(Aa)$
  - $f(Aa) < f(AA)$



# Autosomal recessive



$Aa \times Aa \rightarrow AA : Aa : Aa : aa$

$aa \times aa \rightarrow aa \text{ (all)}$

$Aa \times aa \rightarrow Aa : aa$



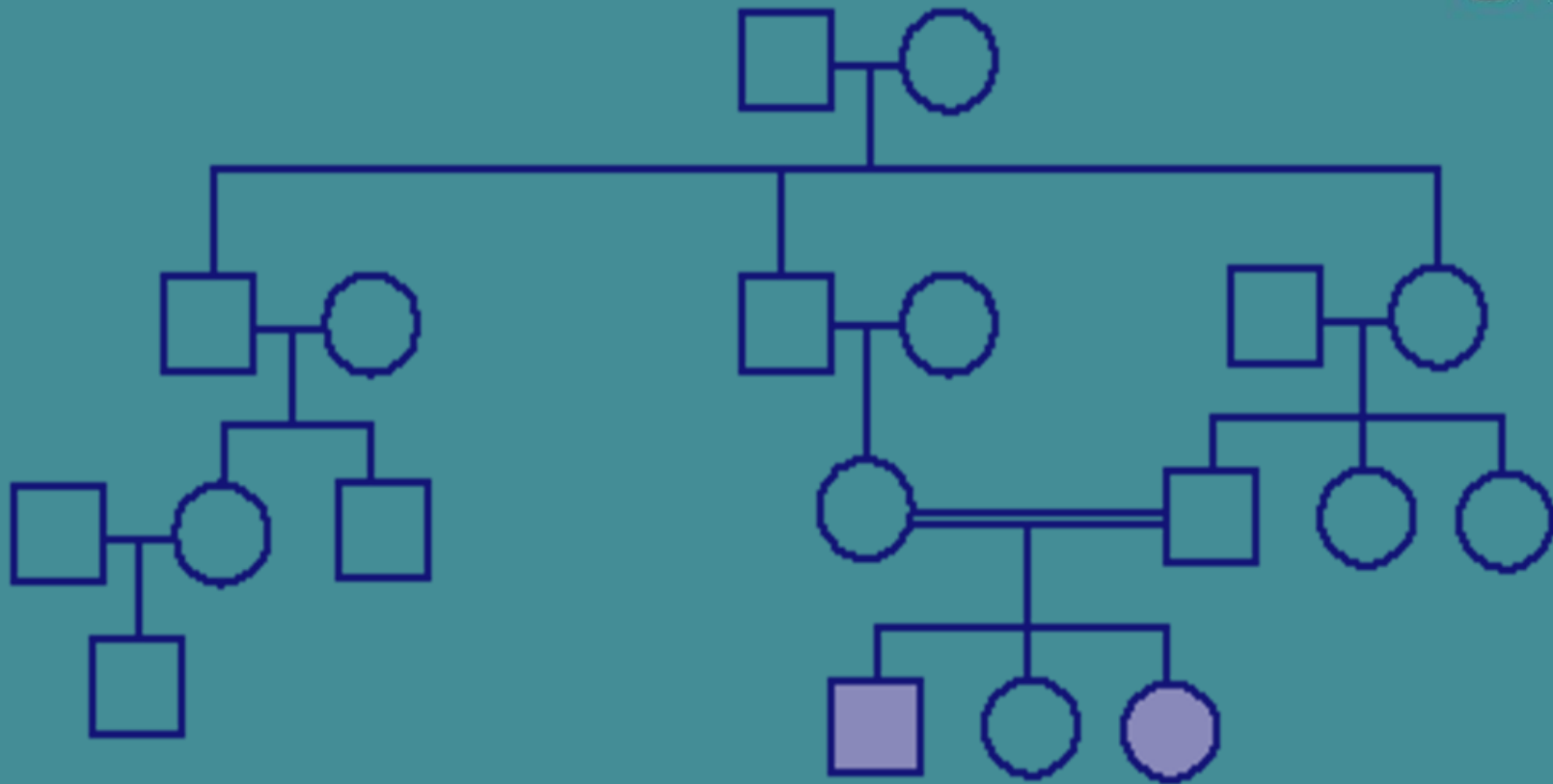

**Inheritance of an Autosomal Recessive Trait**

# Cystic Fibrosis (CF)



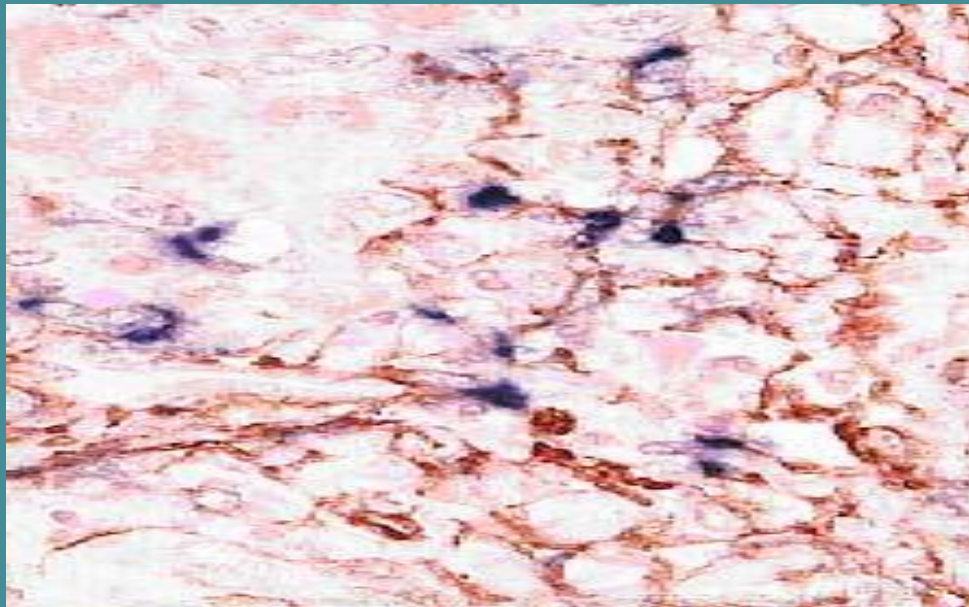

566



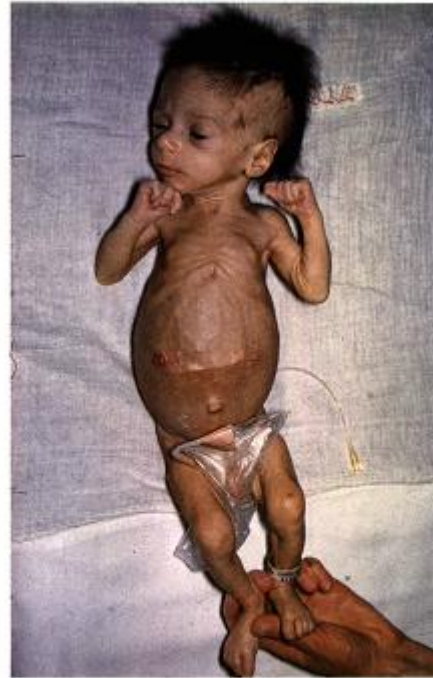

**566 Cystic fibrosis.**

*Note:* Emaciated appearance in a neonate, distended abdomen.

*Other features:* Meconium ileus, steatorrhoea, chronic pulmonary disease, salt loss and dehydration.

*Inheritance:* Autosomal recessive.



# Tay-Sachs disease ( GM2-Gangliosidosis )

Affected infants appear normal until about 3-6 months of age but then gradually undergo progressive neurological deterioration until death at 2-4 years. The effects of neuronal cell death can be seen directly in the form of so-called cherry-red spot in the retina.







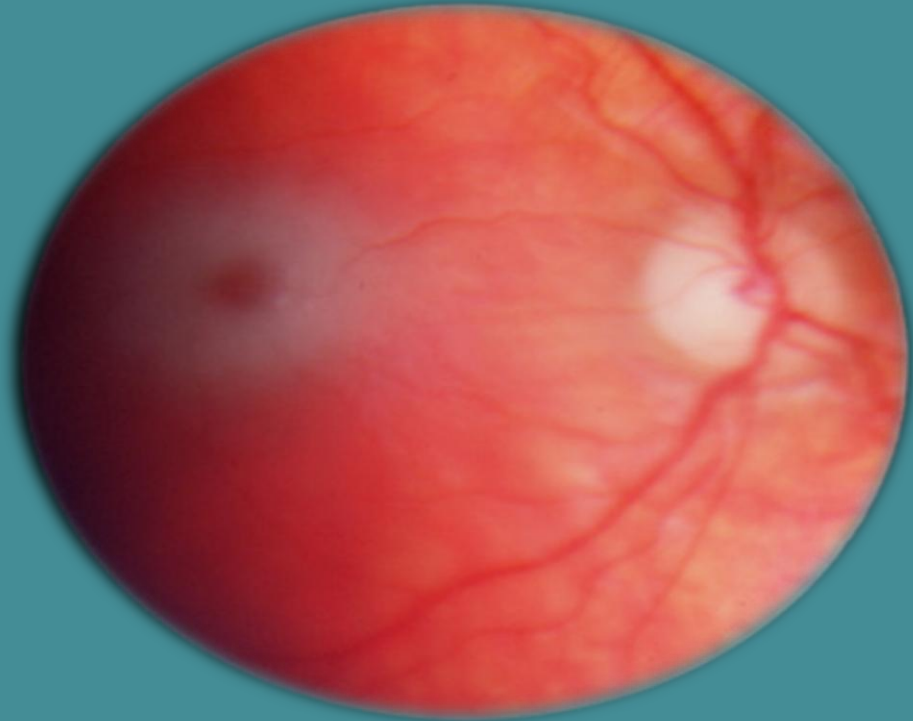

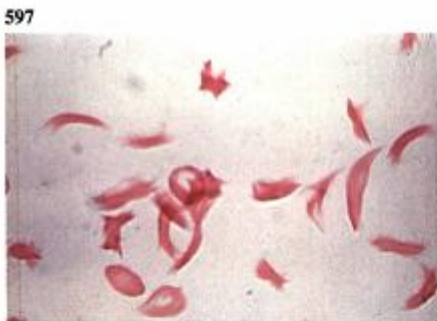

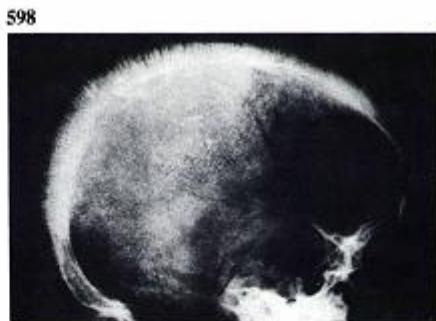

**597 and 598 Sickle cell anaemia.**

*Note:* Hypochromic anaemia with sickle and target cells.

*X-ray:* *Note* – ‘hair on end’ appearance of the bones of the cranial vault.

*Inheritance:* Autosomal recessive. Heterozygotes are very common in some parts of Africa and in peoples of African origin. Heterozygote detection is simple and should be carried out when couples of African origin marry. Antenatal diagnosis is possible both by fetal blood sampling and by DNA analysis of amniotic fluid cells. The disease is caused by a single amino-acid substitution in the  $\beta$ -globin chain.

**599  $\alpha$ -Thalassaemia.**

*Note:* Hydrops fetalis in the severe lethal form.

*Other features and inheritance:* There are two  $\alpha$ -globin loci. Clinical features depend on the number of  $\alpha$ -globin genes absent (see Table 24). Antenatal diagnosis possible.



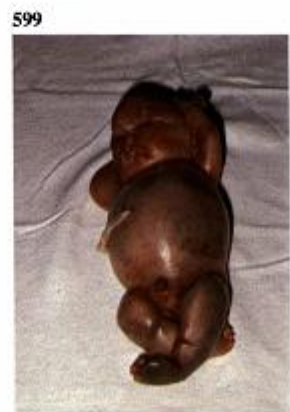

**Table 24 Types of  $\alpha$ -thalassaemia**

Condition	Number of Hb $\alpha$ genes active	Clinical features	Main haemoglobins
Normal	4	—	A, A <sub>2</sub>
‘Silent carrier’	3	—	A, A <sub>2</sub>
$\alpha$ -Thal trait	2	Mild anaemia	A, A <sub>2</sub>
Hb H disease	1	Severe anaemia	H( $\beta_4$ ) A
Hydrops fetalis	0	Hydrops, fetal demise	Barts ( $\gamma_4$ )

**600**



**600 and 601 B-Thalassaemia.**

*Note:* Enlarged liver and spleen due to extramedullary haematopoiesis. The face on the right shows broadening of nasal bridge and alveolar ridge.

*Other features:* Anaemia, haemosiderosis and demise in the second decade.

*Inheritance:* Autosomal recessive, there are different molecular forms. Antenatal diagnosis possible by fetal blood sampling and DNA analysis of amniotic fluid cells in some cases.

**601**





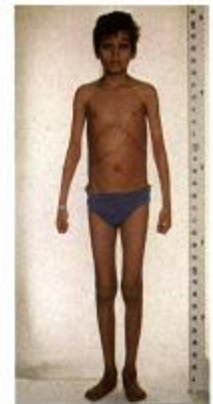

# Pseudodominance in Autosomal Recessive Inheritance

Occasionally matings between an unaffected heterozygote and an affected homozygote are observed. One parent is affected, and the expected segregation ratio among children is 1:1. Since this segregation pattern mimics that found with dominant inheritance, this situation is aptly named “pseudodominance.” Fortunately for genetic analysis, such matings are very rare.



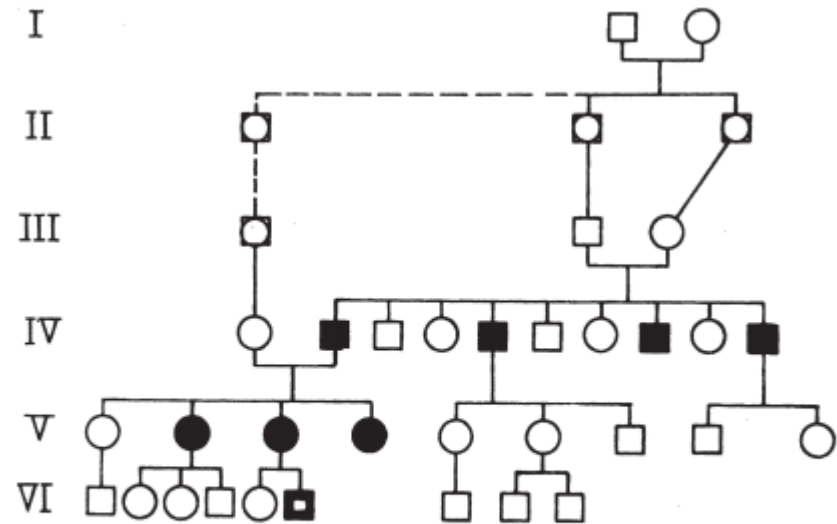

**Fig. 5.9** Pedigree of pseudodominance of alkaptonuria, an autosomal-recessive condition.  $\blacksquare$ , Suspected alcaptonuric;  $\circ$ , sex unknown. (From Milch [53])



# Genetic heterogeneity



(Harris, 1953; Fraser, 1956)

An apparently uniform phenotype being caused by two or more different genotypes.

## # Allelic

A particular phenotype may be caused by mutations at different loci (locus heterogeneity) or by different mutant alleles at the same locus (allele heterogeneity).

## # Locus (Non-allelic)

# Allelic heterogeneity





- Allelic heterogeneity is the phenomenon in which different mutations at the same locus causes a similar phenotype. For example, [β-thalassemia](#) may be caused by several different mutations in the [β-globin](#) gene.



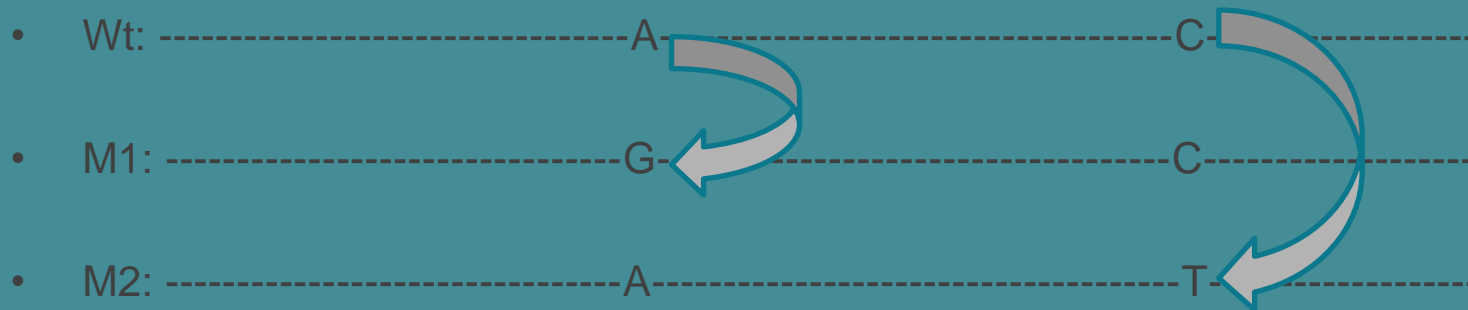

# Locus heterogeneity



- Locus heterogeneity is a single disorder, trait, or pattern of traits caused by mutations in genes at different chromosomal loci.

# Locus Heterogeneity

## Retinitis Pigmentosa



- A common cause of visual impairment due to photoreceptor degeneration associated with abnormal pigment distribution in the retina.

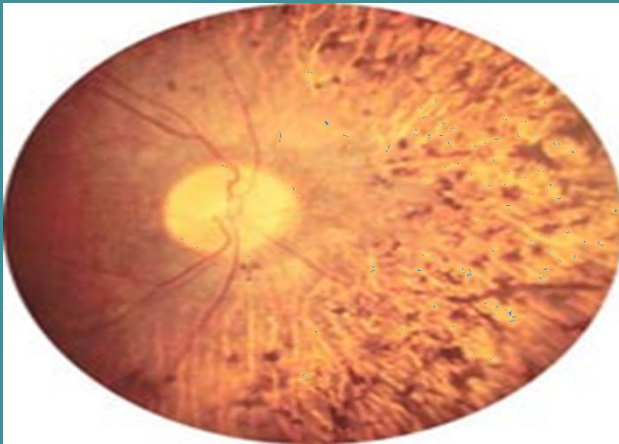

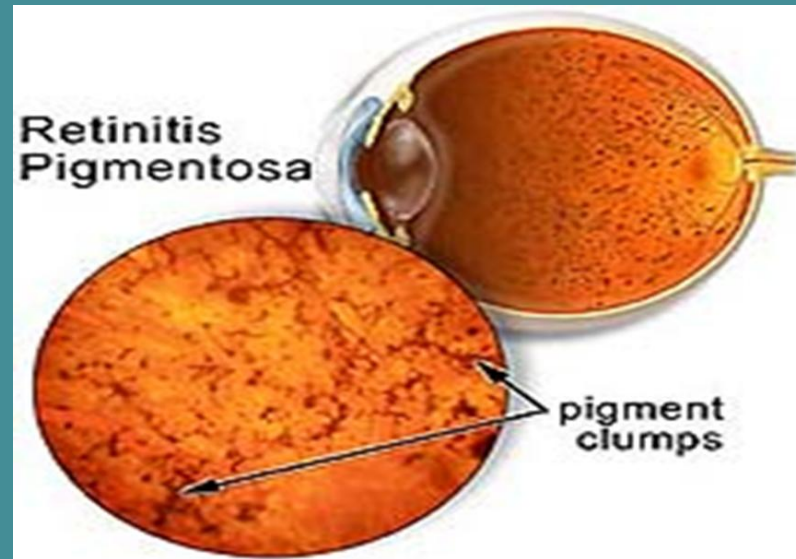

A group of hereditary diseases with degeneration of photoreceptors in the retina

Night blindness

Progressive loss of vision

Frequency about 1:3500



Typical fundus with pigment changes, narrow vessels, and pale, waxy optic nerve

Frequency of the different genetic forms

25% autosomal dominant  
20% autosomal recessive  
8% X-chromosomal  
47% Mode of inheritance uncertain in an individual patient

Important diagnostic signs

Fundus:  
narrow vessels  
pale optic nerve  
macula changes  
widened light reflex  
pigment epithelium changes  
electroretinogram extinguished

Secondary changes in the anterior chamber:  
vitreous body changes

Cataract  
Myopia

## A. Retinitis pigmentosa

normal	CTAG		mutant	CTAG
—	C		—	
—	A	Tyr 26	—	
—	T		—	
—	G		—	
—	A	Glu 25	—	
—	G		—	
—	C		—	
—	T	Phe 24	—	
—	T		—	
—	C		—	
—	C	Pro 23	—	C
—	C		—	A His
—	C		—	C
—	G	Ser 22	—	
—	A		—	
—	C		—	
—	G	Arg 21	—	
—	C		—	
—	A		—	

## B. Mutation in rhodopsin



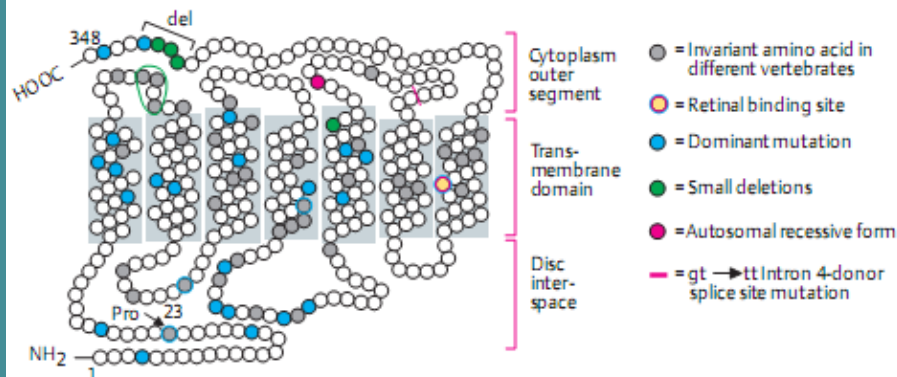

## C. Mutations in rhodopsin

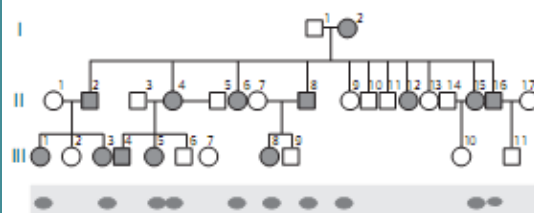

1. Pedigree with autosomal dominant retinitis pigmentosa due to mutation in codon 23 (P23H)

2. Autoradiogram of hybridization of amplified DNA fragments in codon 23 with oligomer 3'-CATGAGCTTCACCGACGCA-5' for the mutant sequence

## D. Demonstration of mutation P23H in codon 23 by oligonucleotides after PCR







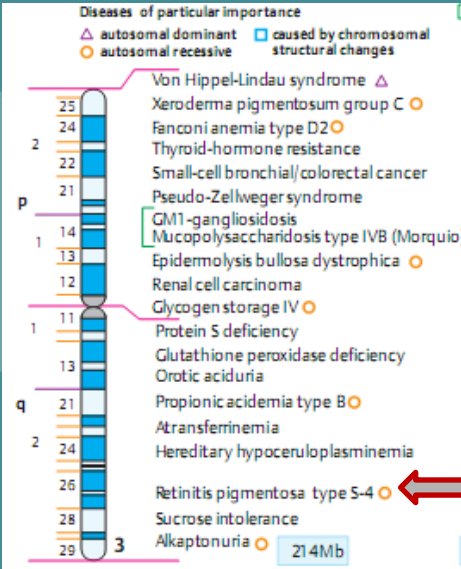

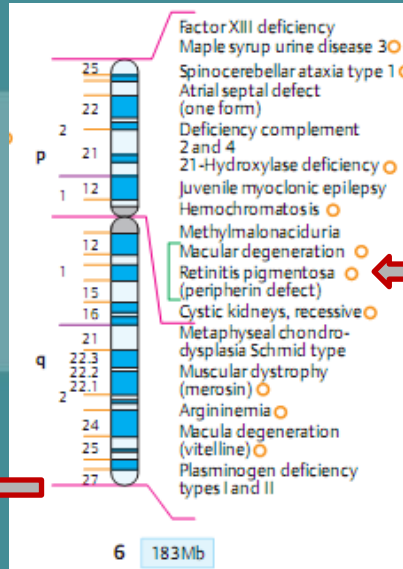

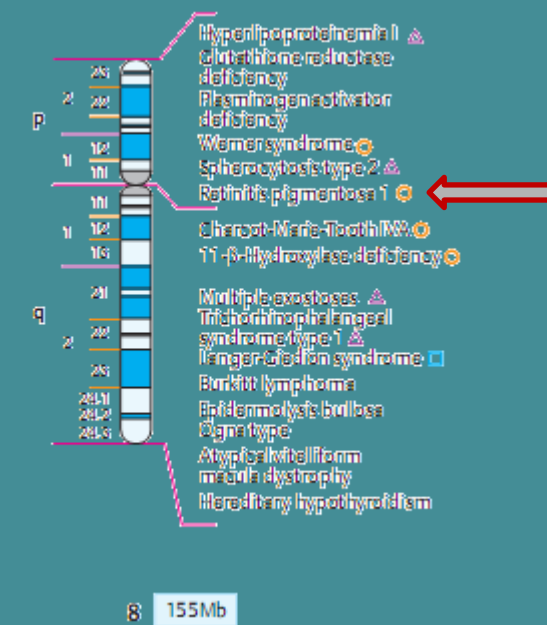

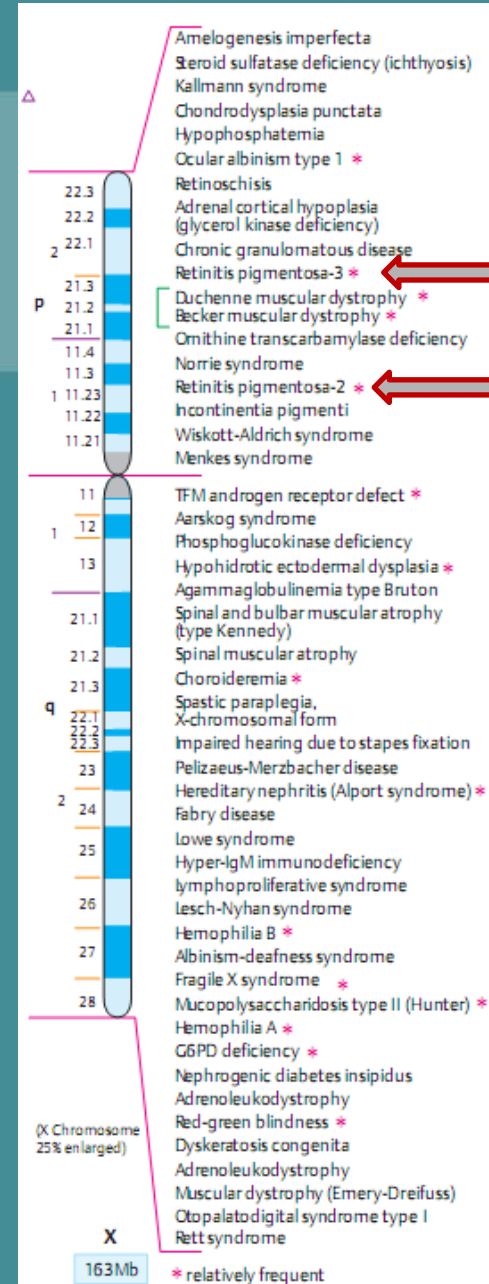

# Locus Heterogeneity

## Ehlers-Danlos syndrome





I. AD

II. A

III. X-linked

( more than 10 different loci )

# Ehlers-Danlos syndrome





- Skin and other connective tissues may be exclusively elastic or fragile because of an underlying defect of collagen structure.



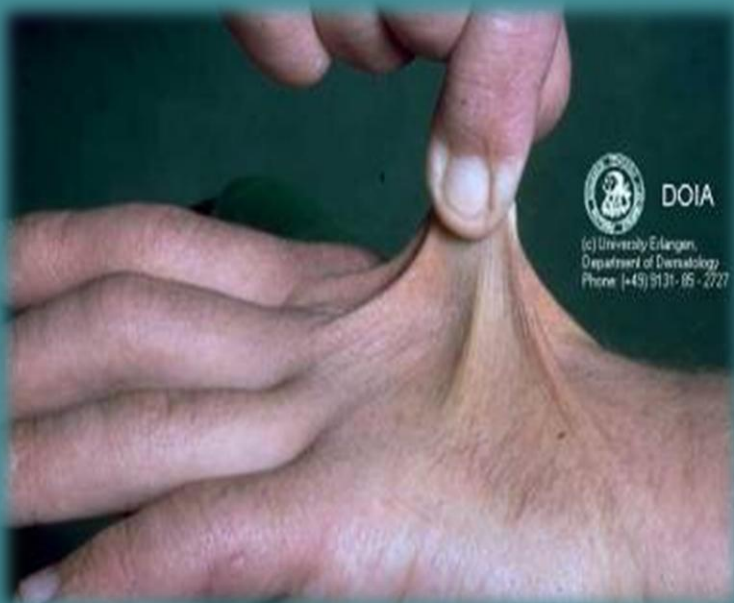

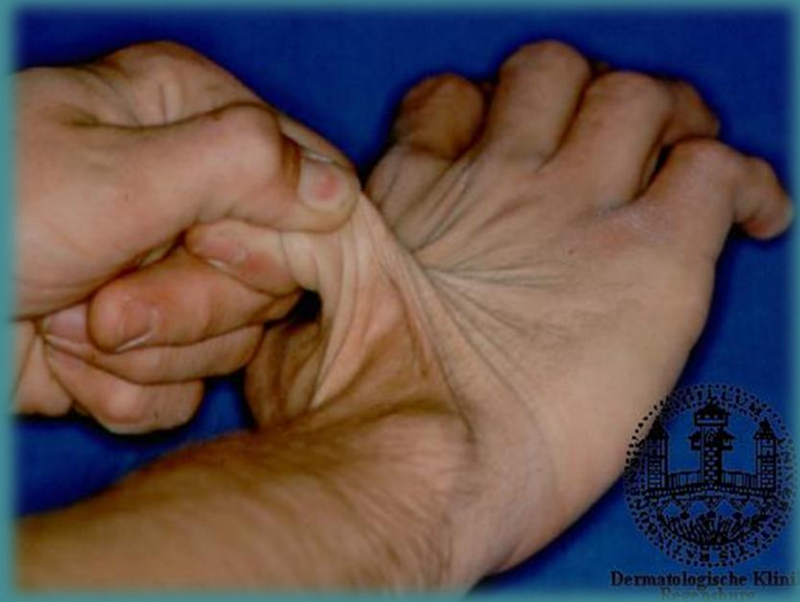



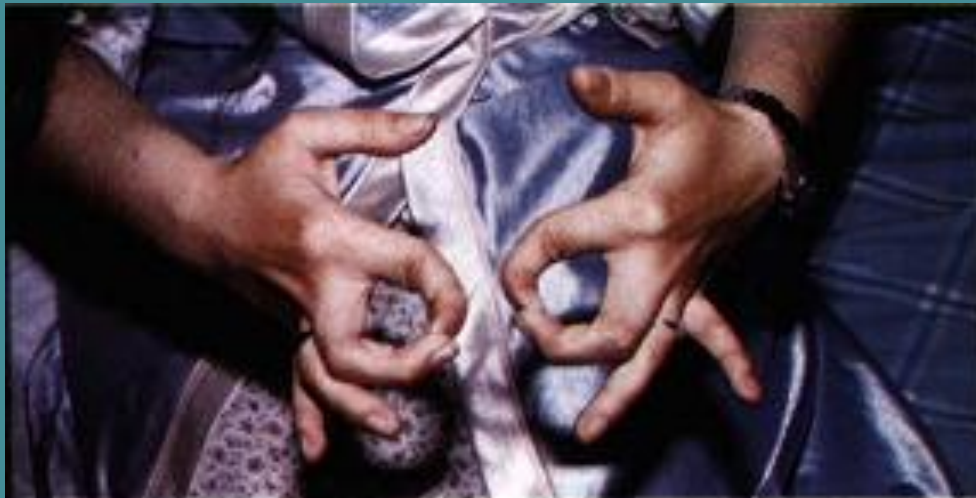

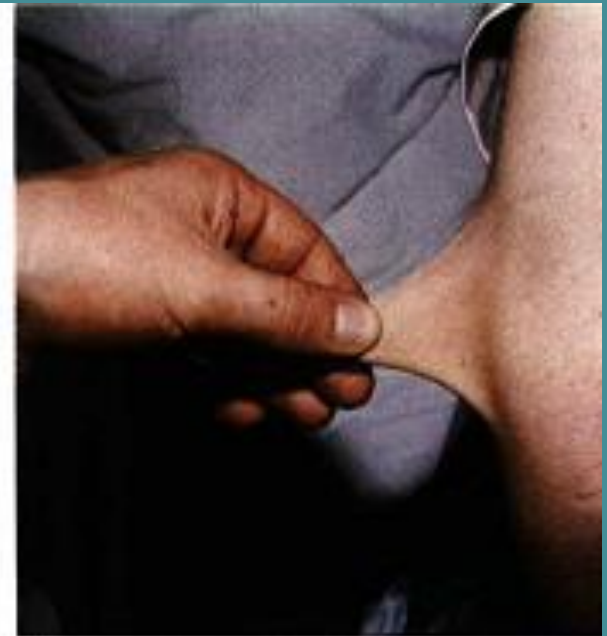

**438 and 439 Ehlers–Danlos syndrome.**

*Note:* Hyperextensible skin and joints.

*Other features:* See Table 8.

*Inheritance:* See Table 8.







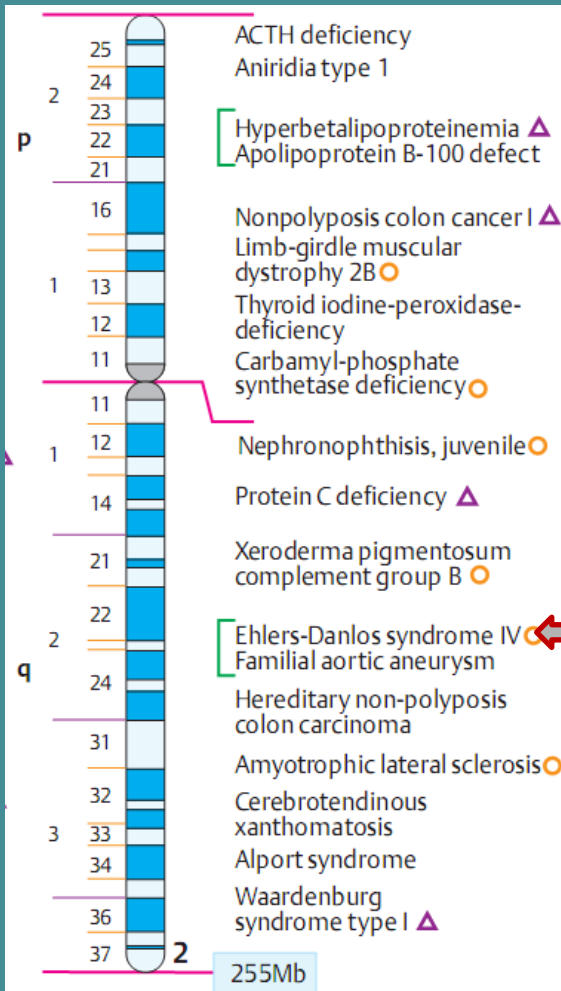

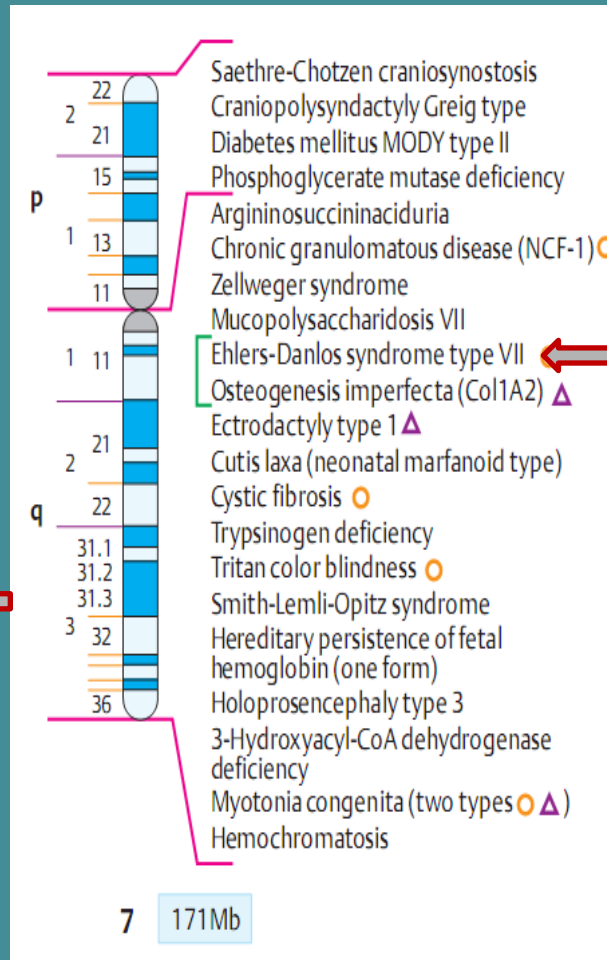

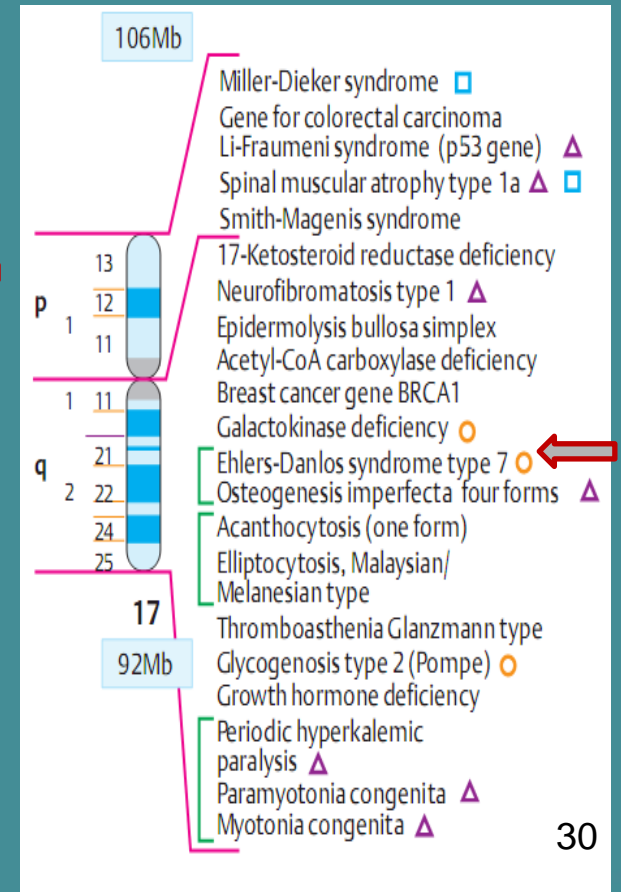

# Locus Heterogeneity

## Osteogenesis Imperfecta

### I. Chr.17

### II. Chr.7

A group of inherited disorders of type1 collagen that predispose a patient to easy fracturing of bones, even with little trauma, and to skeletal deformity.



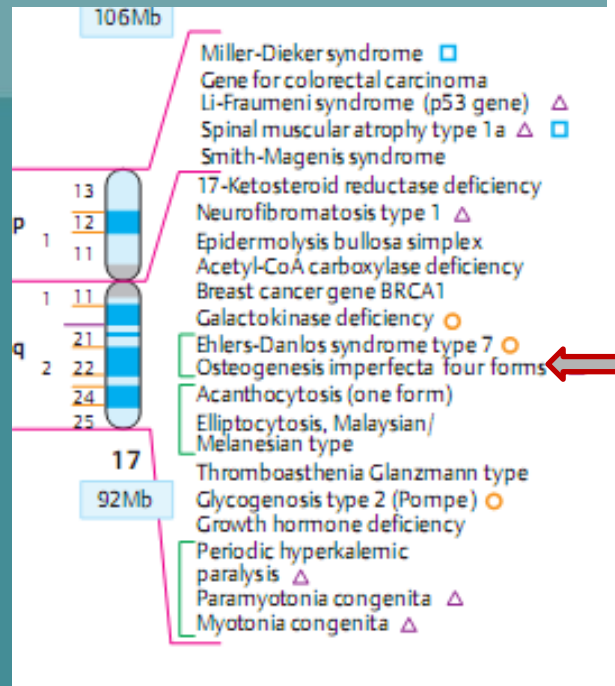

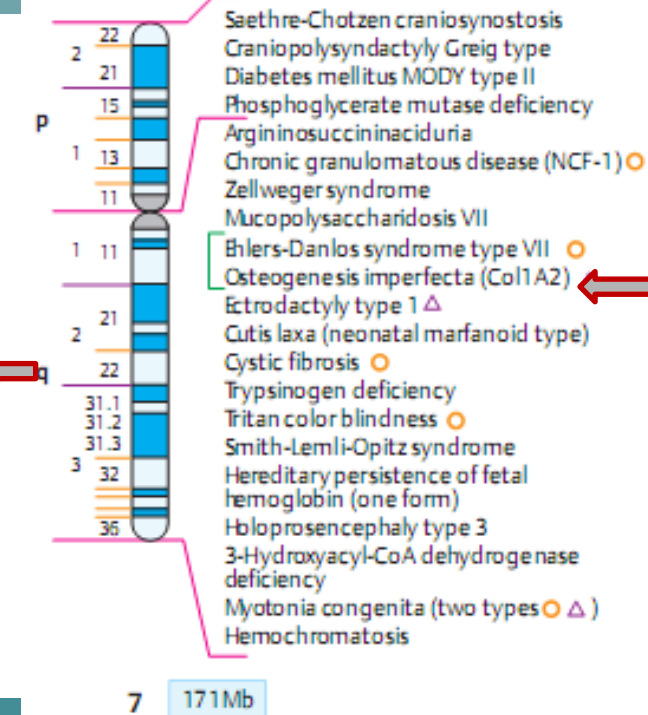

# Osteogenesis Imperfecta





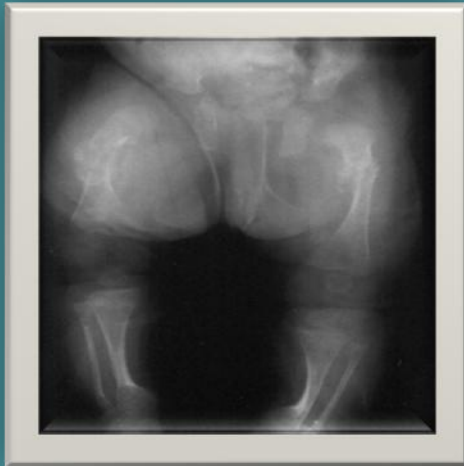

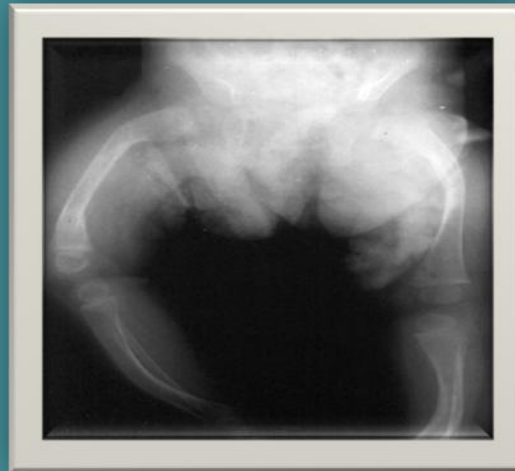

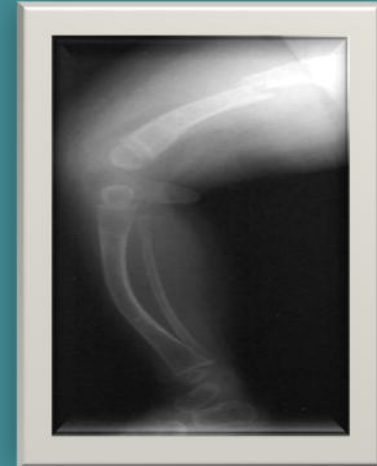

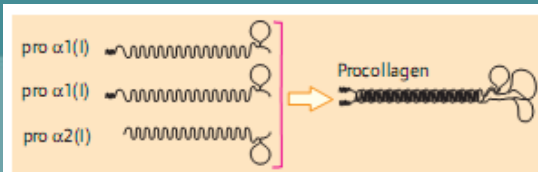

### 1. Normal



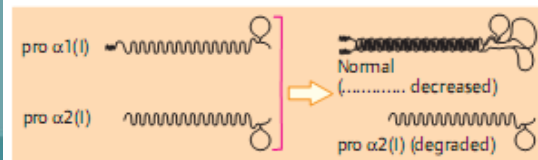

### 2. Decreased synthesis of procollagen $\alpha 1(I)$



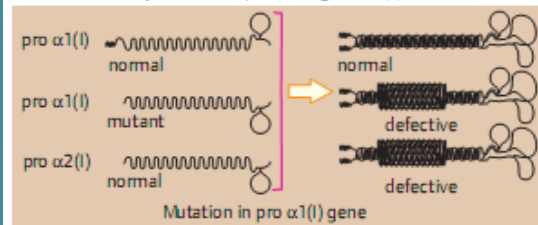

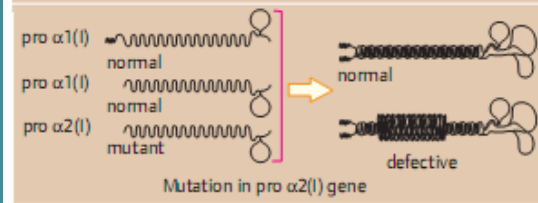

### 3. Defective procollagen due to a mutation

#### A. Molecular mechanisms in osteogenesis imperfecta

#### The position of mutations determine the phenotype



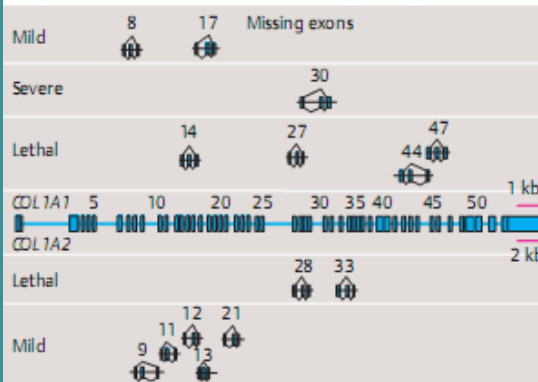

#### B. Mutations and phenotype



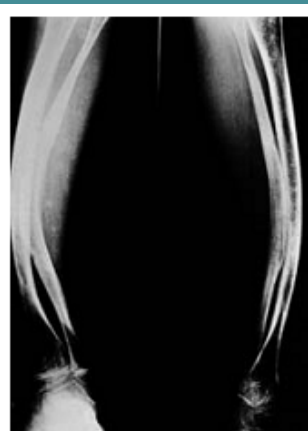

1. Bone deformation (OI type IV)



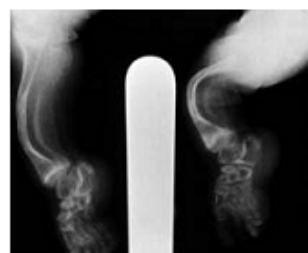

2. Severe deformation (OI type III)



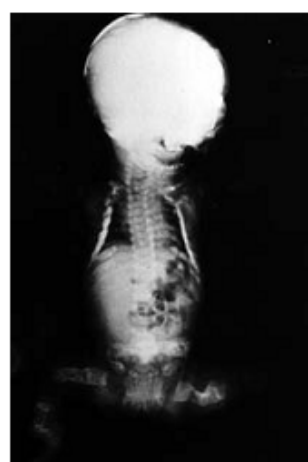

3. Fatal form (OI type II)

#### C. Different forms of osteogenesis imperfecta

288



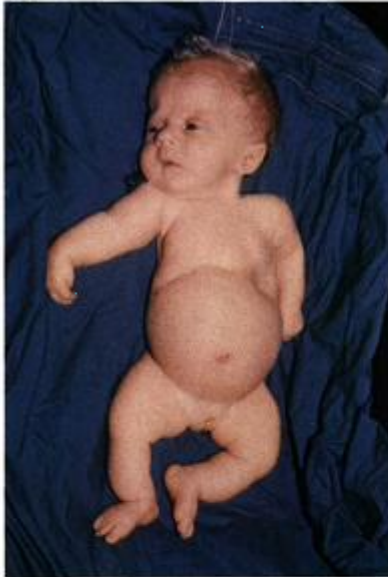

289



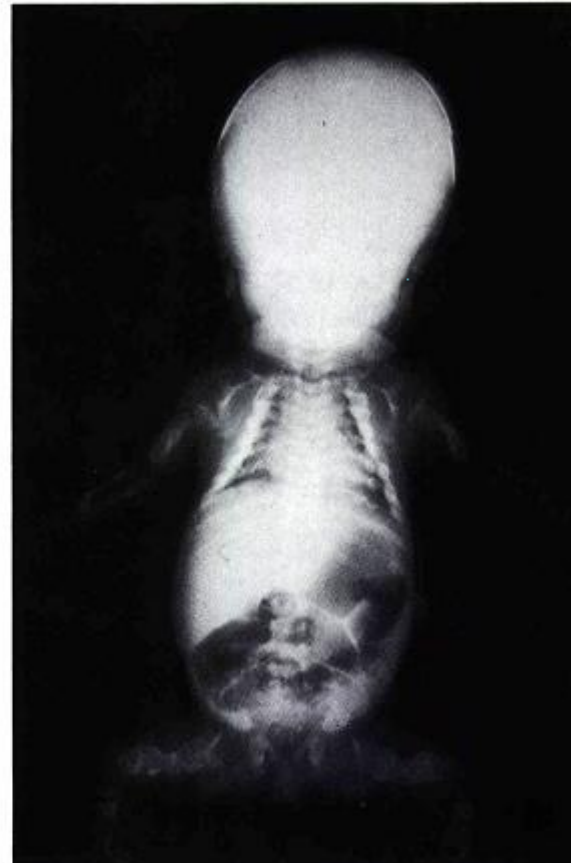

**288 and 289 Osteogenesis imperfecta – congenital lethal type.**

*Note:* Bowing of limbs, narrow deformed chest, beaked nose and high forehead.

*X-rays: Note* – gross shortening of long bones ('crumpled' appearance) with multiple fractures. The ribs are beaded due to multiple fractures *in utero*.

*Other features:* Wormian bones in the skull.

*Inheritance:* Some well-documented autosomal recessive sibships have been reported, but many cases are sporadic. A recurrence risk of 1 in 20 after a sporadic case is appropriate.

# Compound Heterozygotes



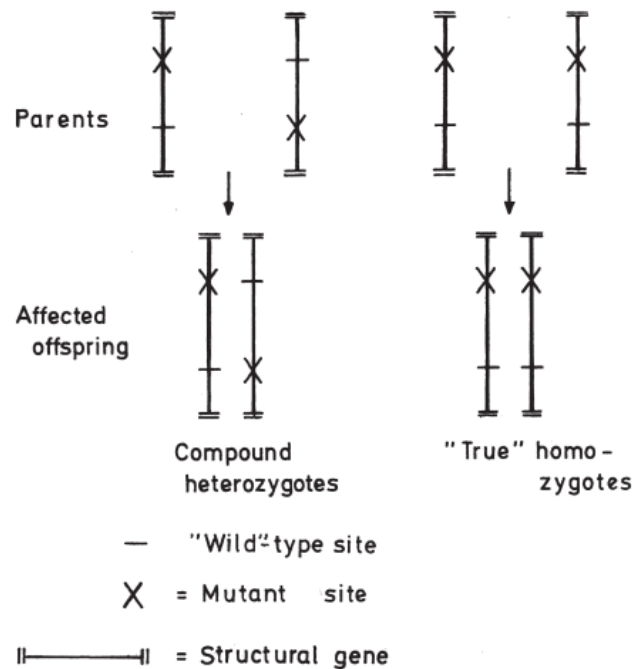

**Fig. 5.10** Formation of a compound heterozygote. Each *line* represents the mutant locus on one chromosome in a parent. Among the many possibilities for mutation, two are shown. If parents are heterozygous for mutations that are at identical sites, the affected child is a "true" homozygote; otherwise, he or she is a compound heterozygote



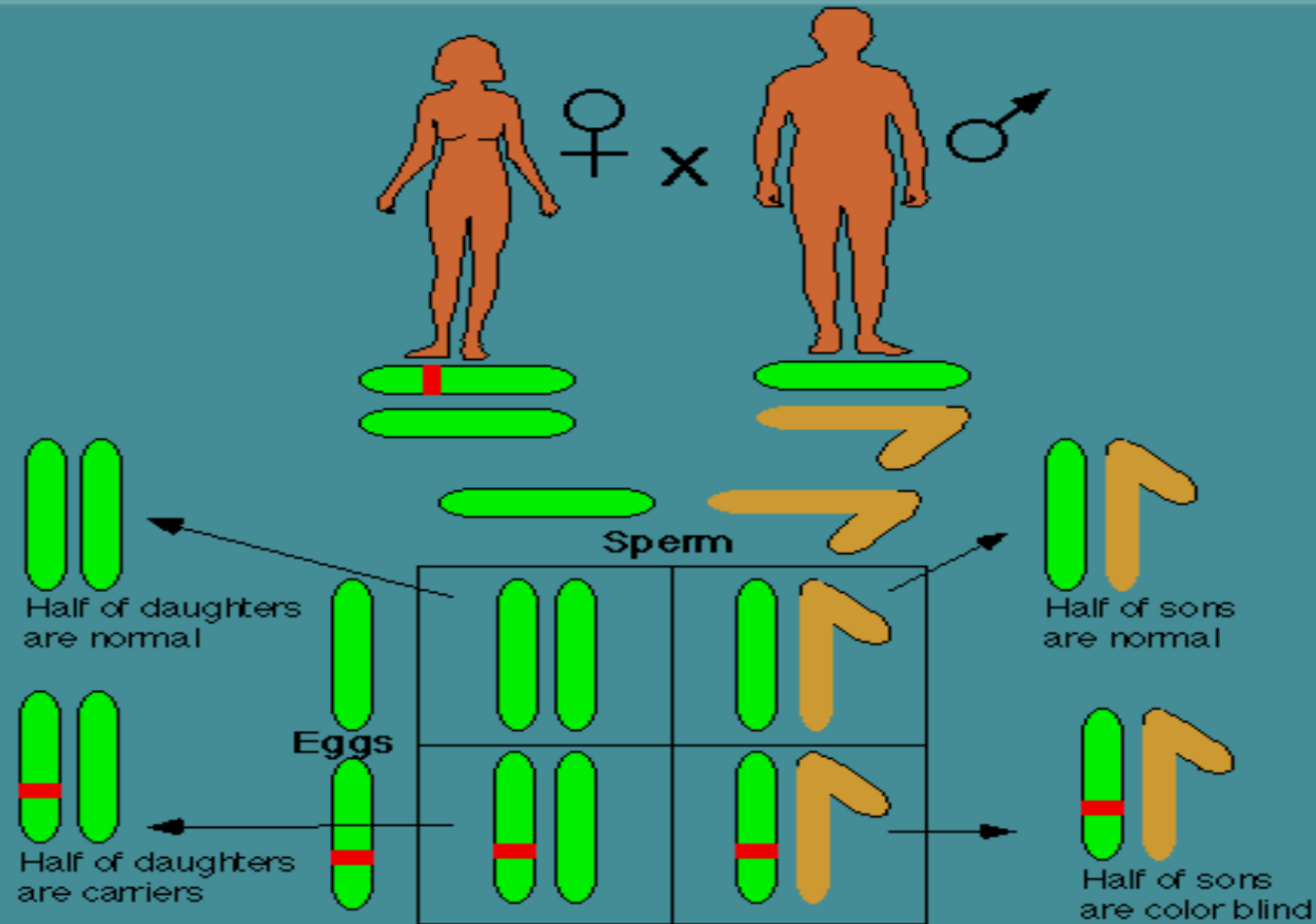

# X-Linked dominant (XD, XLD)



- $a$ : Wt
- $A$ : M

Male	Female
$X^AY$ : Affected	$X^AX^A$ : Affected (Homozygous)
$X^aY$ : Normal	$X^AX^a$ : Affected (Heterozygous)
	$X^aX^a$ : Normal

- Frequency:

$$f(X^AX^A) + f(X^AX^a) = 2 f(X^AY)$$



# X-Linked dominant



$X^A Y$  (Affected)  $\times$   $X^a X^a$  (Normal)



♂:  $X^a Y$  (Normal) ; ♀:  $X^A X^a$  (Affected)

$X^a Y$  (Normal)  $\times$   $X^A X^a$  (Affected)



♂:  $X^a Y$  (Normal) :  $X^A Y$  (Affected) ;

♀:  $X^A X^a$  (Affected) :  $X^a X^a$  (Normal)

♀  $X^A X^a$  (Affected)

Affected father or Affected mother

♂  $X^A Y$  (Affected)



Affected mother



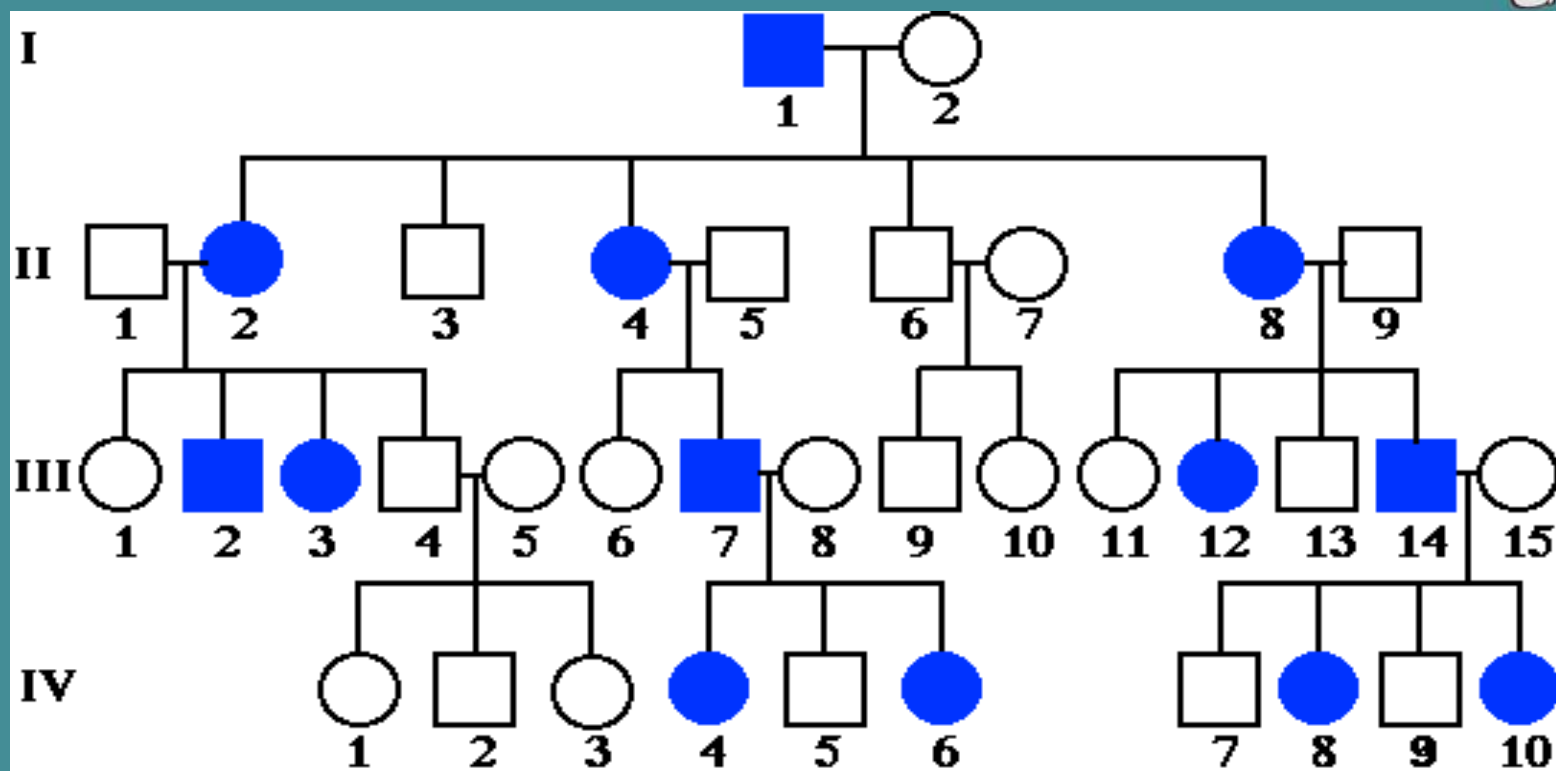

Pedigree 5. X-linked dominant inheritance.

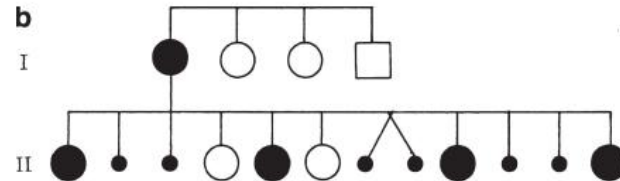

40



# Incontinentia Pigmenti type 2 (IP2)

- Skin rash that begins in infancy
- Progress to thickening and hyperpigmentation
- Eventually, scarring and thinning
- Microcephaly
- Mental retardation
- Small or absent teeth
- Loss of hair
- Occurs exclusively in females (is lethal in hemizygote males)



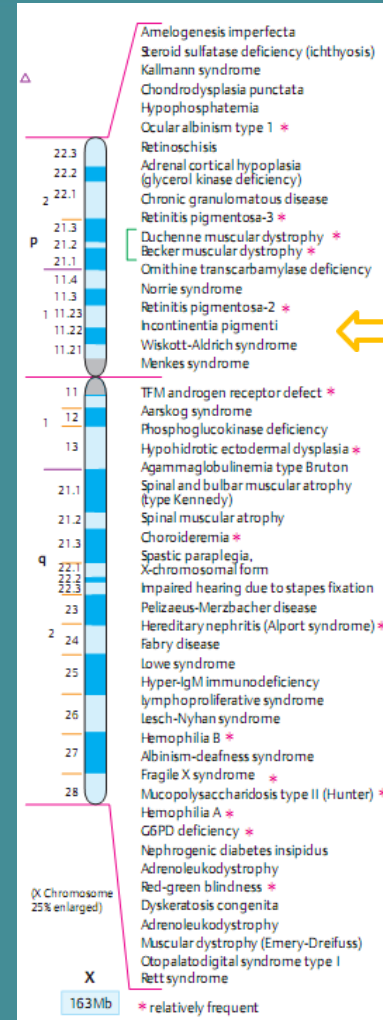

## IP2





416



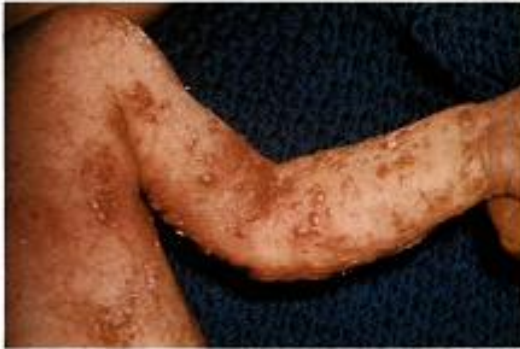

417







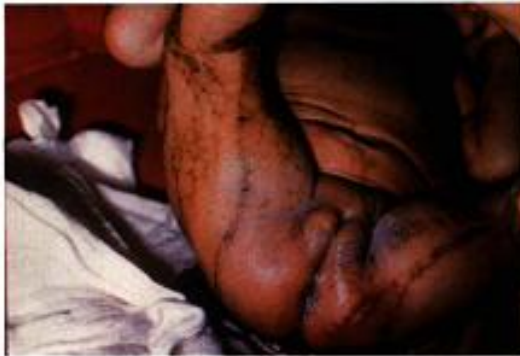

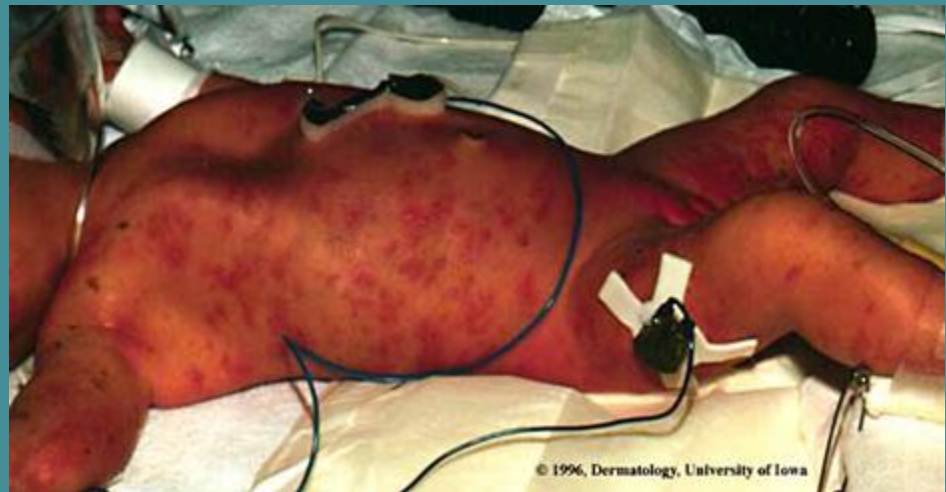

199



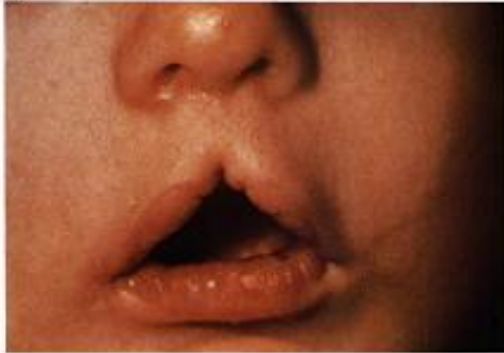

200



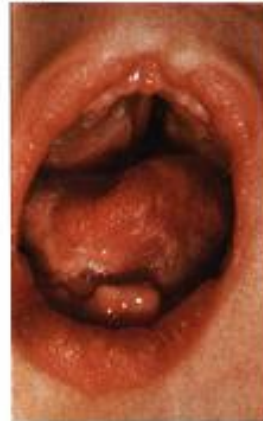

201



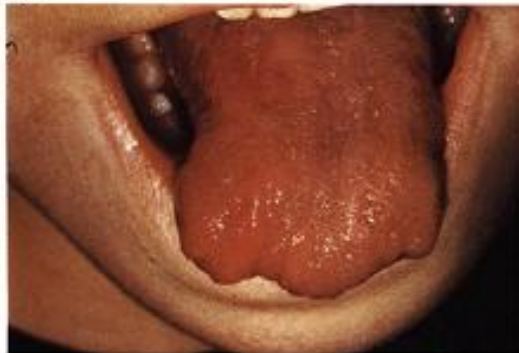

202



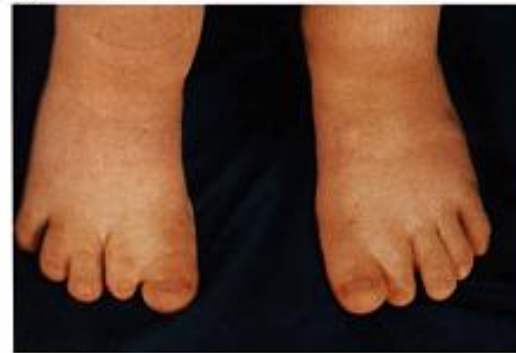

**199–202 Oro-facio-digital syndrome type 1.**

*Note:* Mid-line cleft of upper lip, cleft of hard and soft palate, multiple oral frenulae, shortening and syndactyly of toes and fingers.

*Other features:* Mental retardation, seizures, polydactyly and renal anomalies.

*Inheritance:* X-linked dominant. Hemizygous males probably die *in utero*.



328



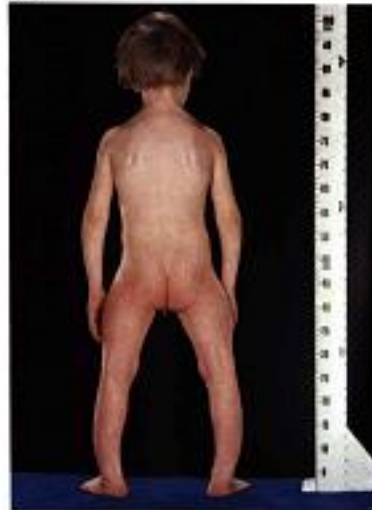

329



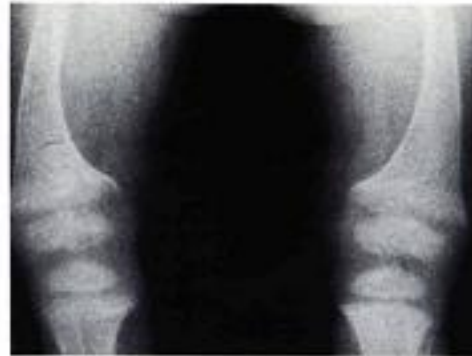

### 328 and 329 Hypophosphataemic rickets.

*X-ray:* Note – metaphyseal widening with splayed, irregular and cupped appearance, rarefaction, coarse trabeculation and curvature of femora.

*Other features:* Curvature of long bones, 'pseudo-fractures', scoliosis, low serum phosphate, moderate elevation of alkaline phosphatase and hyperphosphaturia.

*Inheritance:* X-linked dominant.



# X-Linked recessive (XR, XLR)



- **A**: Wt
- **a**: M

Male	Female
$X^A Y$ : Normal	$X^A X^A$ : Normal
$X^a Y$ : Affected	$X^A X^a$ : Normal (Carrier)
	$X^a X^a$ : Affected

- Frequency:

$$f(X^A X^A) > f(X^A X^a)$$

$$f(X^a Y) = \sqrt{f(X^a X^a)}$$

# X-Linked recessive



$X^A Y$  (Normal)  $\times$   $X^a X^a$  (Affected)



♀ :  $X^A X^a$  (Carrier) ;  $X^a Y$  (Affected)

---

$X^A Y$  (Normal)  $\times$   $X^A X^a$  (Carrier)



♀ :  $X^A X^A$  (Normal) :  $X^A X^a$  (Carrier) ;

♂ :  $X^A Y$  (Normal) :  $X^a Y$  (Affected)

---

$X^a Y$  (Affected)  $\times$   $X^A X^A$  (Normal)

♀ :  $X^A X^a$  (Carrier) ; ♂ :  $X^A Y$  (Normal)

## X-linked recessive, carrier mother



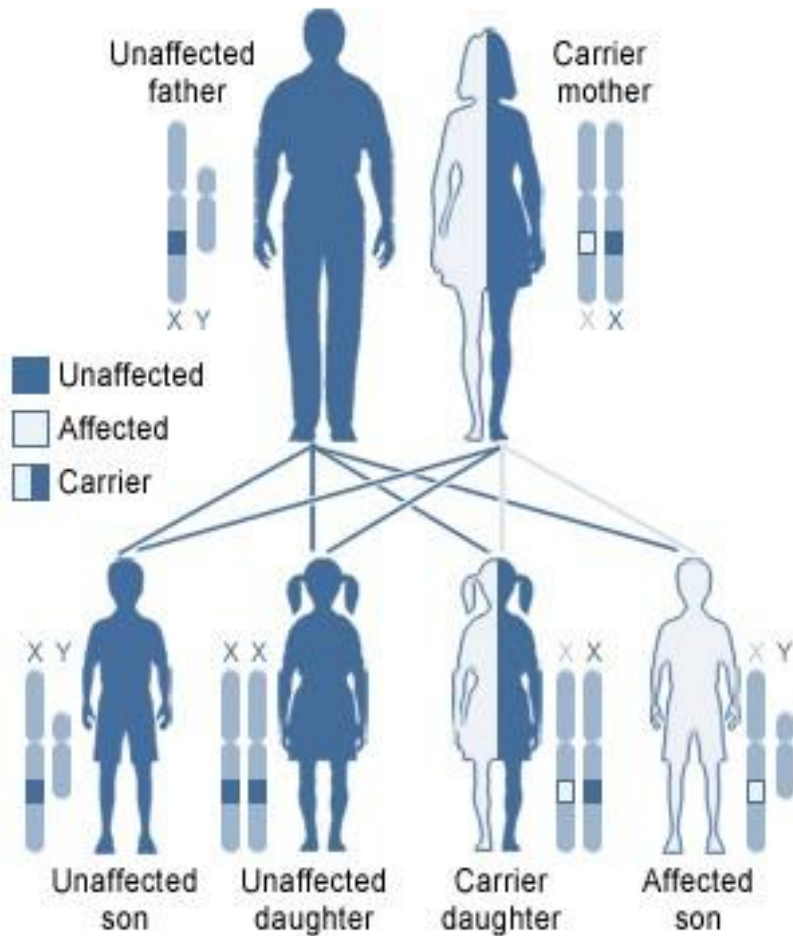

U.S. National Library of Medicine





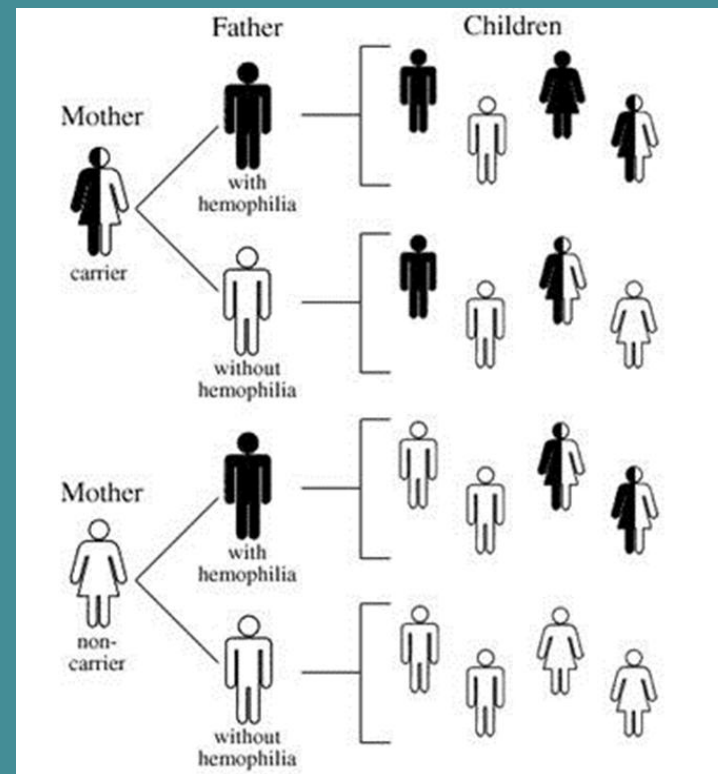

# Hemophilia A

## 604 Haemophilia A.

*Note:* Swollen knee due to haemarthrosis.

*Other features:* Severe bruising tendencies. Progressive joint deformity if untreated. Factor VIII deficiency.

*Inheritance:* X-linked recessive. Carrier detection tests possible but are not 100% reliable. Antenatal diagnosis possible by fetal blood sampling.

604

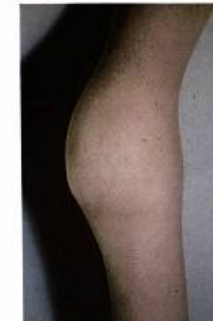

- Royal ( classic ) Hemophilia
- Deficiency of factor VIII :

<1% **Severe**

2-5% **Moderate**

5-30% **Mild**



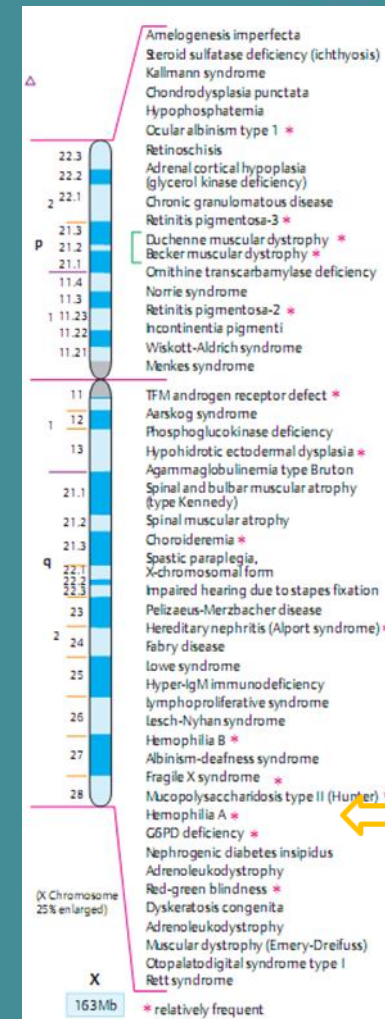

# Hemophilia B

## CHRISTMAS DISEASE

- Deficiency of factor IX
- Both are characterized by bleeding into soft tissues, muscles, and weight bearing joints.



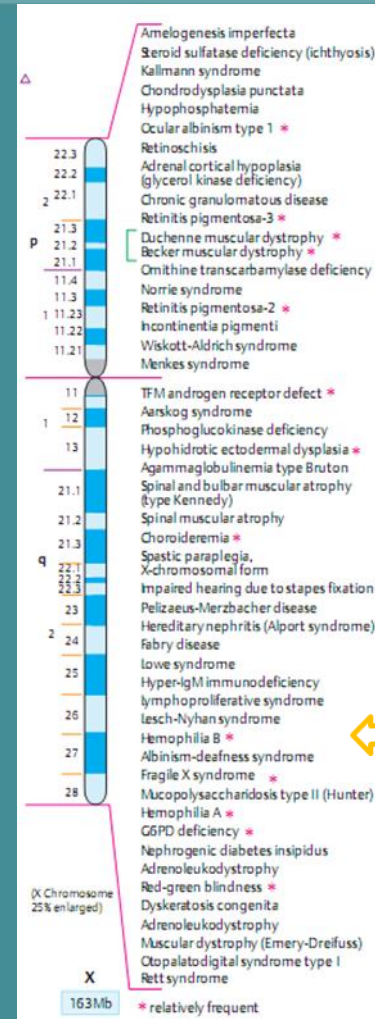

# Duchene Muscular Dystrophy (DMD)



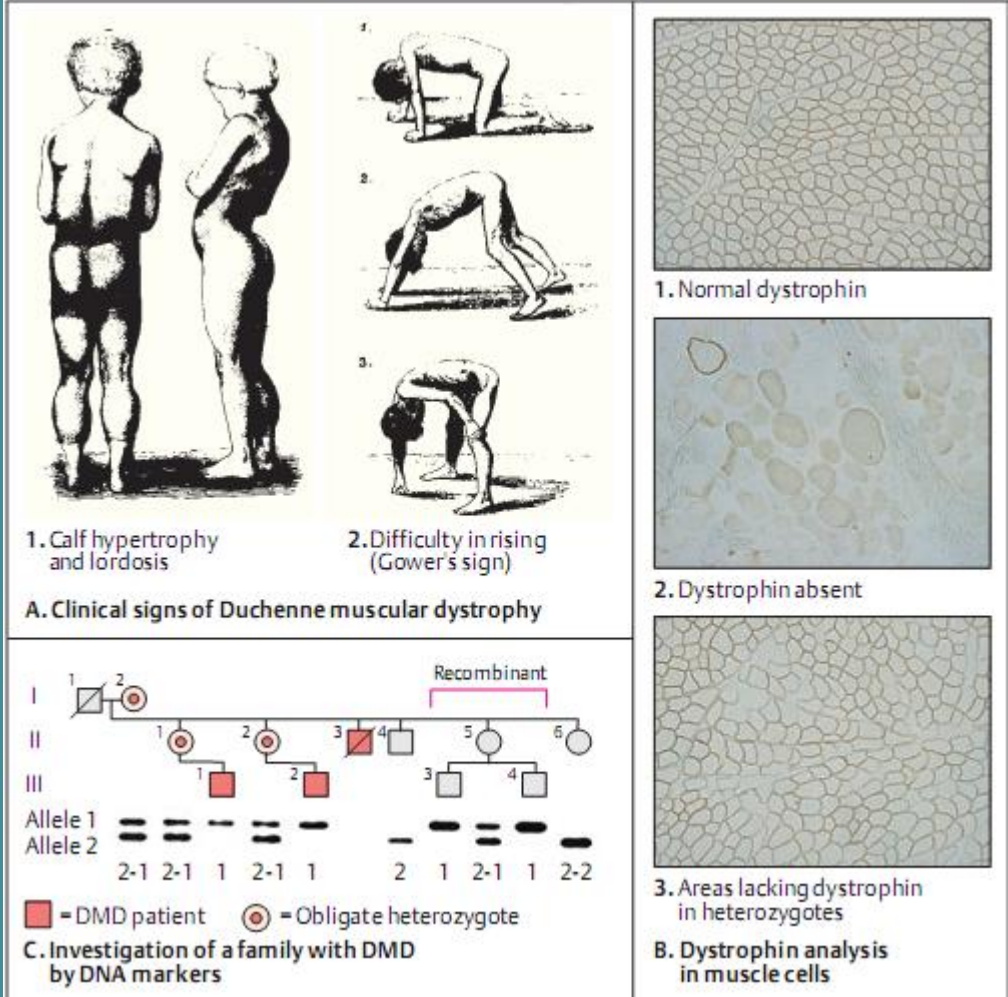

# DMD





483



484



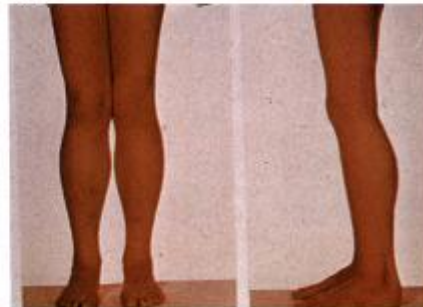

## 483 Duchenne muscular dystrophy.

*Note:* Pseudohypertrophy of calves, proximal wasting in boy. Sister is a possible carrier.

*Other features:* Onset 2–3 years, mental retardation in some, scoliosis, cardiomyopathy, wheelchair bound by 11 years and death by end of 2nd decade.

*Inheritance:* X-linked recessive. One-third of all cases are thought to be new mutants. Measurement of serum creatine kinase in possible female heterozygotes may be used for carrier detection. Results of three separate tests should be combined statistically with pedigree data in order to arrive at a final probability.

## 484 Becker dystrophy.

*Note:* Pseudohypertrophy in a teenage boy who is still ambulant.

*Other features:* Proximal muscles of shoulder and pelvic girdle affected. Onset in 1st or 2nd decade, still ambulant at 11 years, generally not wheelchair bound before 3rd decade and occasional cardiomyopathy.

*Inheritance:* X-linked recessive.







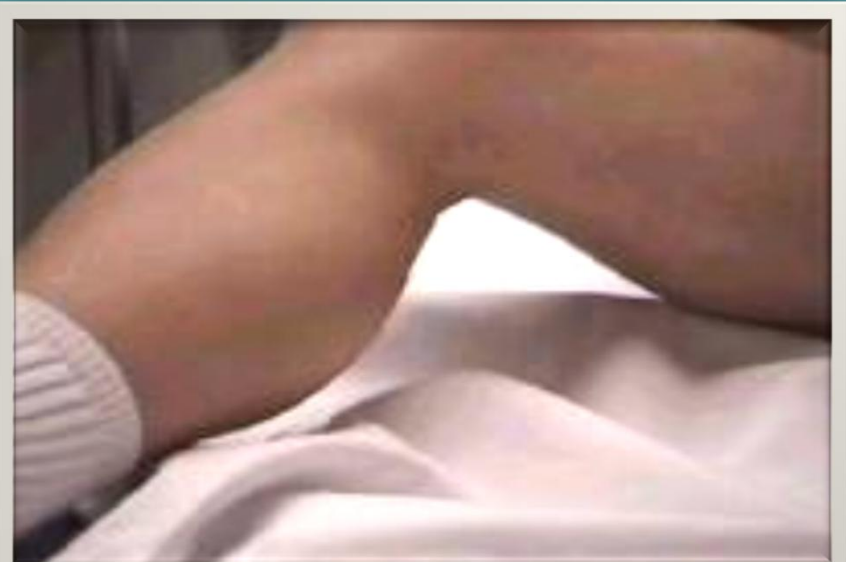

**547 Growth hormone deficiency.**

*Note:* Severe short stature, mid-facial hypoplasia, prominent foreheads in offspring of consanguineous parents (these children are cousins from a highly inbred pedigree).

*Inheritance:* Most commonly autosomal recessive. X-linked recessive and autosomal dominant families have been described.

**547**







557



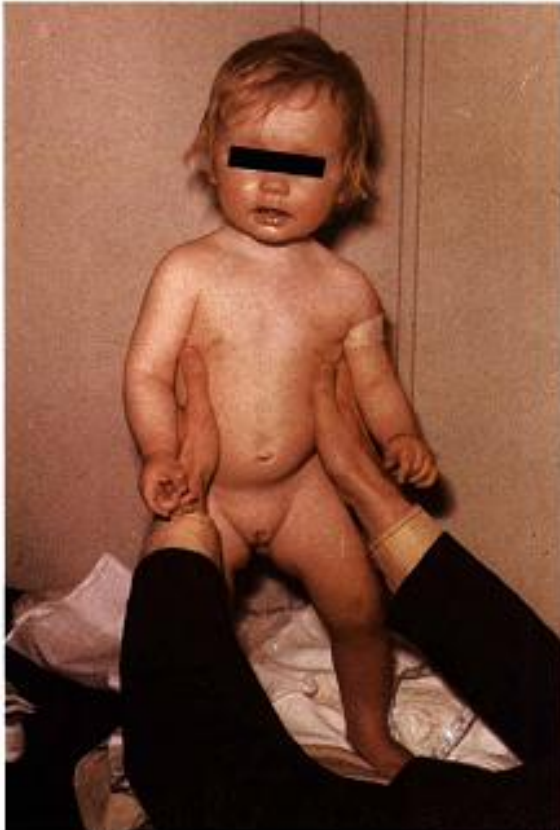

**557 Testicular feminisation.**

*Note:* Normal female habitus, scar in right groin where a testis was found in the inguinal canal.

*Other features:* 46, XY (male) karyotype, shortened vagina and absent uterus and end-organ unresponsiveness to testosterone.

*Inheritance:* X-linked recessive.

# Antagonizers





- New mutation
- UPD (Uniparental disomy)
- LOH (Loss of heterozygosity)
- Non-Paternity
- Reduced penetrance
- X-inactivation (Manifesting heterozygote)

# Reduced penetrance



- Penetrance in genetics is the proportion of individuals carrying a particular variant of a gene (allele or genotype) that also express an associated trait (phenotype). In medical genetics, the penetrance of a disease-causing mutation is the proportion of individuals with the mutation who exhibit clinical symptoms. For example, if a mutation in the gene responsible for a particular autosomal dominant disorder has 95% penetrance, then 95% of those with the mutation will develop the disease, while 5% will not.

# Variable expressivity





- Although some genetic disorders exhibit little variation, most have signs and symptoms that differ among affected individuals. Variable expressivity refers to the range of signs and symptoms that can occur in different people with the same genetic condition. For example, the features of Marfan syndrome vary widely— some people have only mild symptoms (such as being tall and thin with long, slender fingers), while others also experience life-threatening complications involving the heart and blood vessels. Although the features are highly variable, most people with this disorder have a mutation in the same gene ([FBN1](#)).

# Marfan syndrome



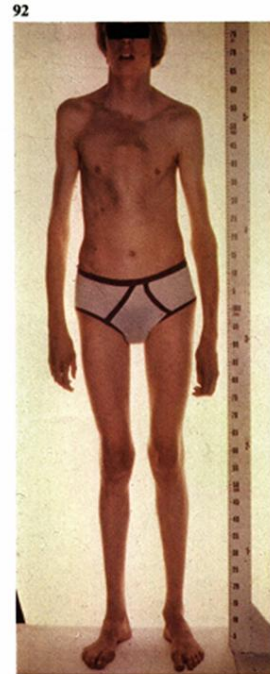

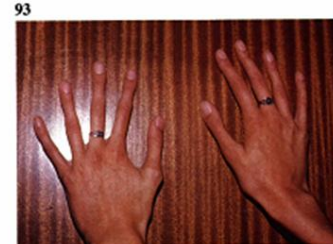

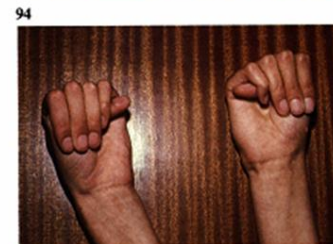

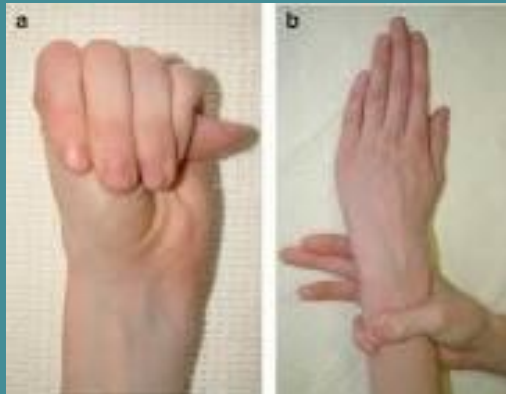

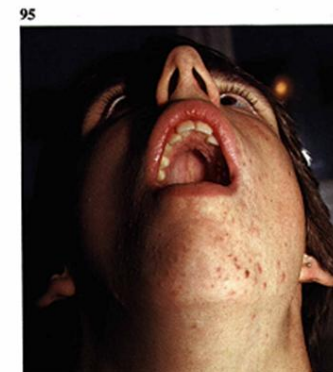

92-95 Marfan syndrome.

Note: Tall stature, reduced upper segment to lower segment ratio, pectus carinatum, long fingers and toes and high-arched palate.

Other features: Joint laxity, lens dislocation, dilatation of aortic root with regurgitation, floppy mitral valve and dissecting aneurysm.

Inheritance: Autosomal dominant.







# Neurofibromatosis type I (NF1)

(Von-Recklinghausen disease)

- Growth of neurofibromas in skin
- Café-au-lait spots
- Lisch nodules
- Mental retardation
- CNS tumors
- Development of cancer of the nervous system or muscle

472



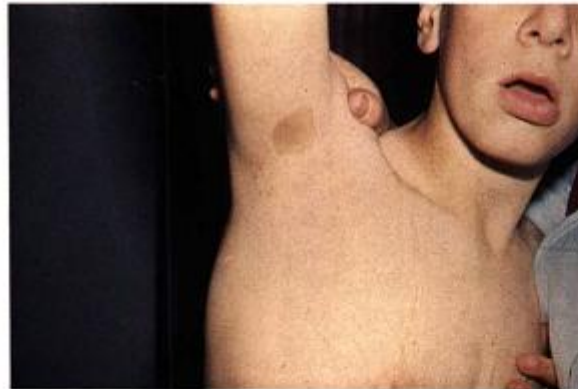

**472–474 Neurofibromatosis (Von Recklinghausen).**

*Note:*

- (a) *Café au lait* spot and freckles in axilla.
- (b) Multiple neurofibromata on limbs and trunk.
- (c) Severe, multiple neuromata.

*Other features:* Pseudarthrosis of the tibia, scoliosis, neoplasms including meningiomas, gliomas, pheochromocytomas, neurofibrosarcoma, acoustic neuromas, mental retardation (5–10%) and hypertension.

*Inheritance:* Autosomal dominant. Fifty per cent of cases are fresh mutants. High penetrance but variable expression.

473



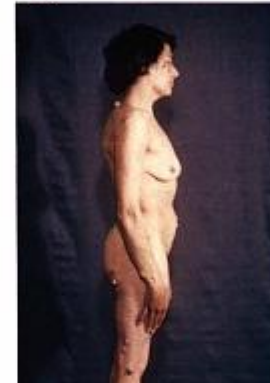

474

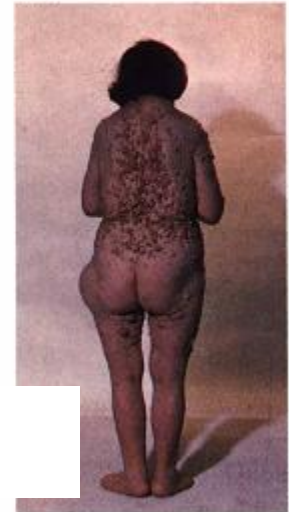

475



## Neurofibromatosis 1 (NF1) (von Recklinghausen disease)

Autosomal dominant  
Frequency 1 in 3000  
Gene locus on 17q11.2  
Café-au-lait spots  
Lisch nodules in the iris  
Multiple neurofibromas  
Skeletal anomalies  
Predisposition to tumors  
of the nervous system  
50% new mutations



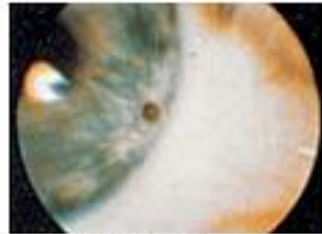

1. Lisch nodule



2. Café-au-lait spot



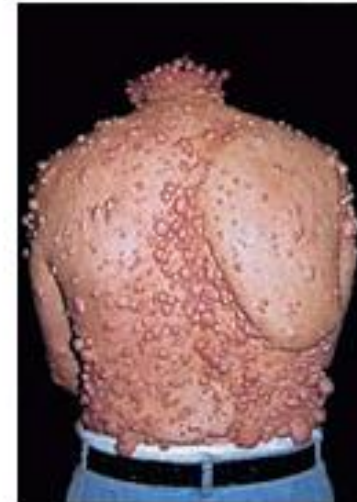

3. Neurofibromas



### A. Main manifestations of neurofibromatosis 1



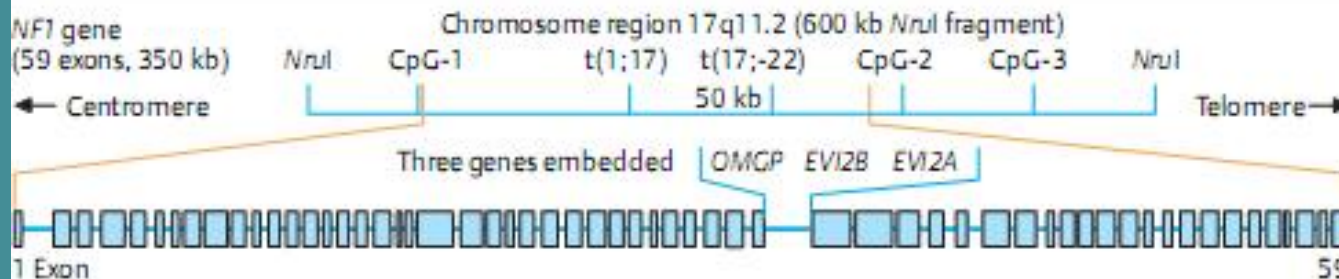

### B. The NF1 gene



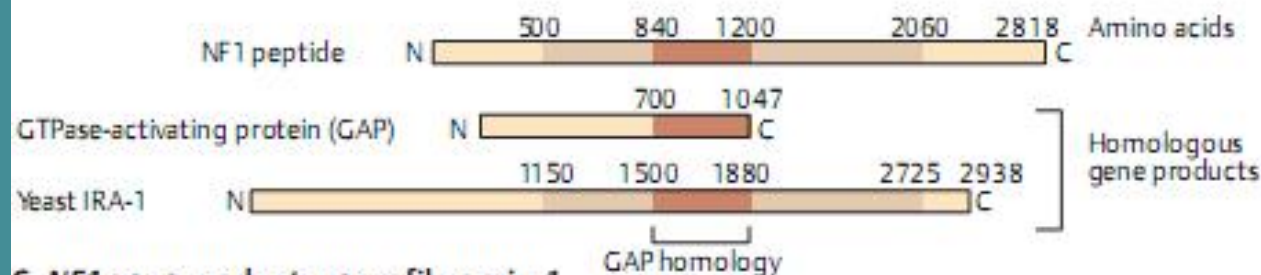

### C. NF1 gene product, neurofibromin-1

# NF1



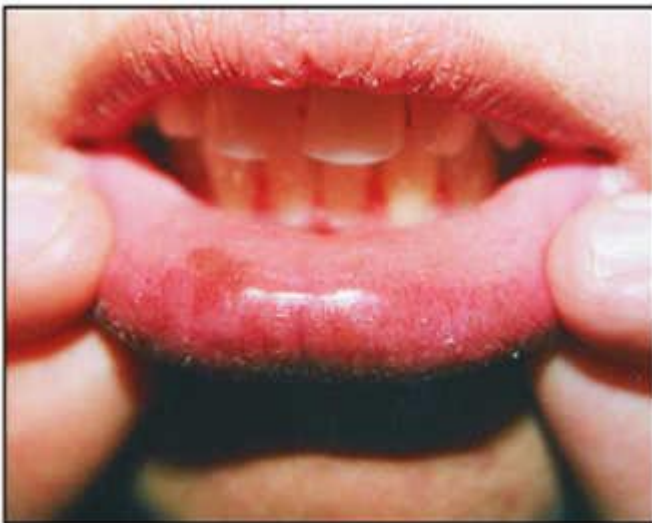

Café-au-Lait spot on the inferior lip mucosa





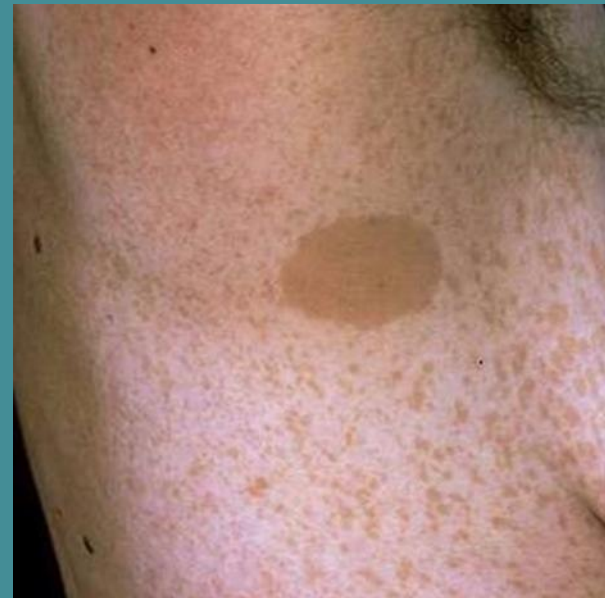

# NF1





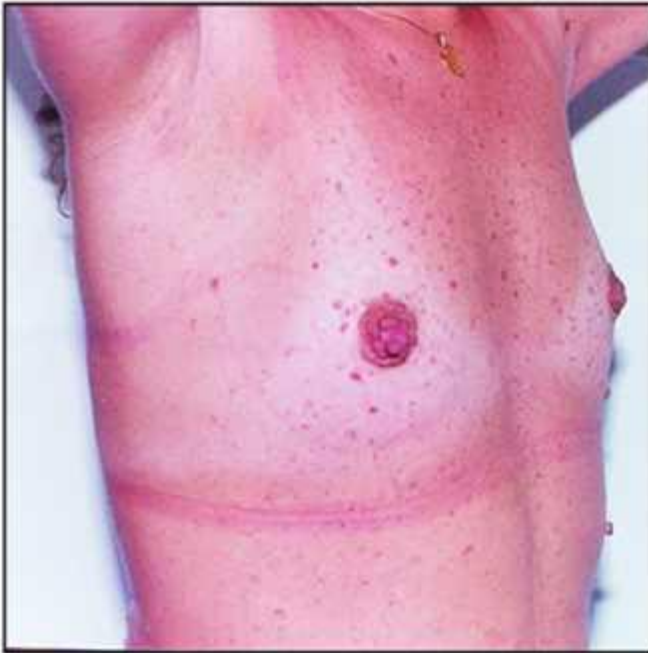

Axillary freckling and neurofibromas.

OPN Anes Gráficas (21) 2042 7882 E-mail: opn\_a@hotmail.com



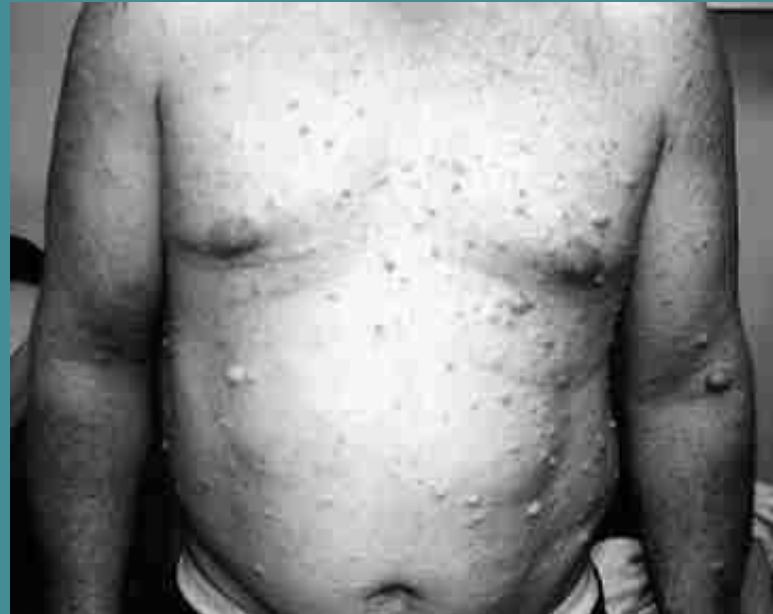

# NF1







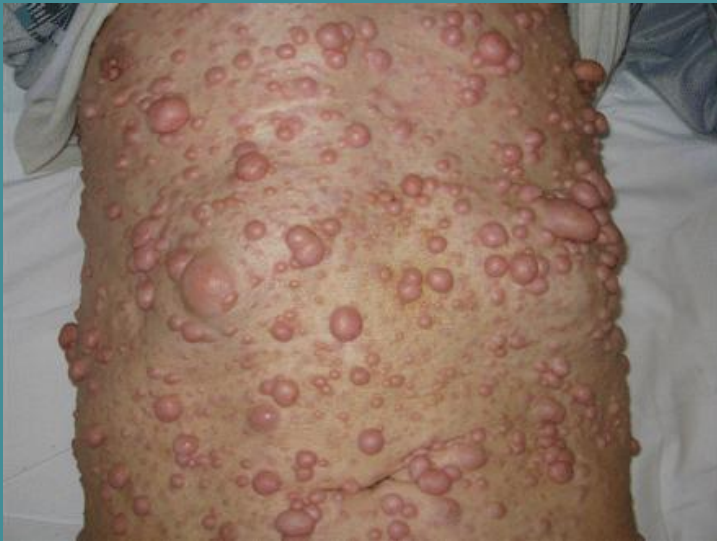

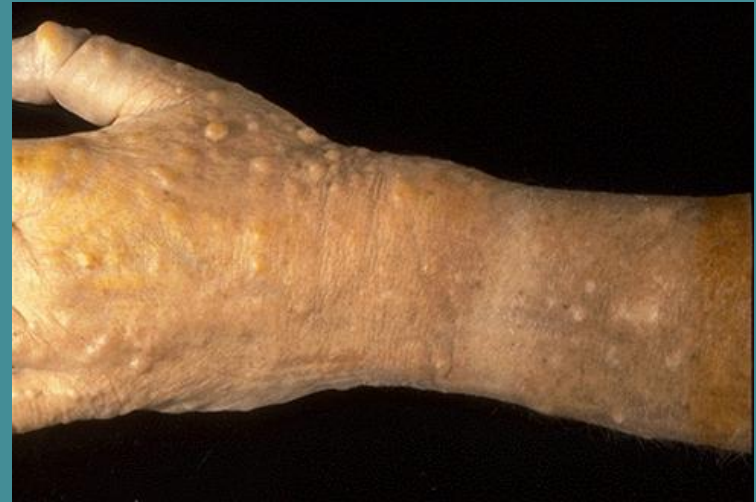

# NF1



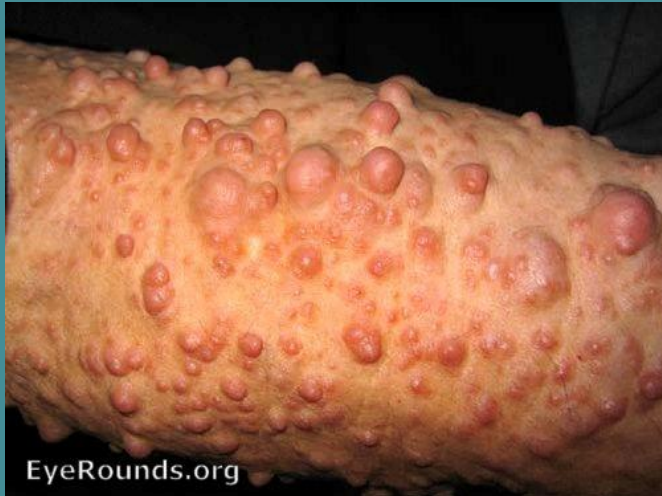

# NF1



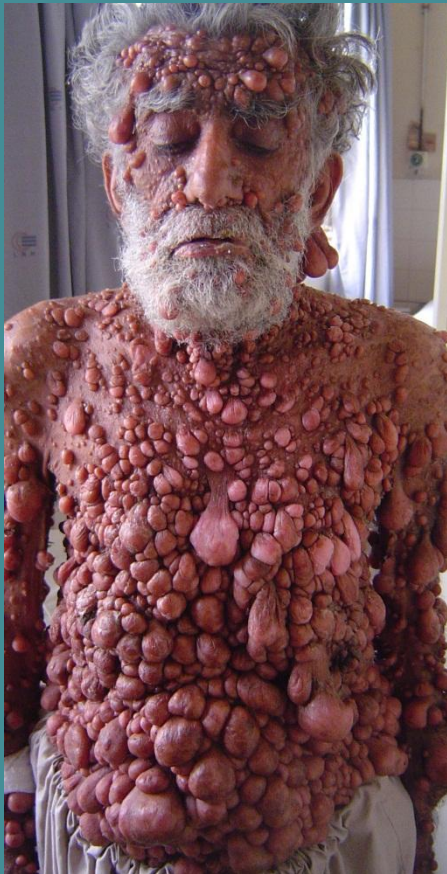

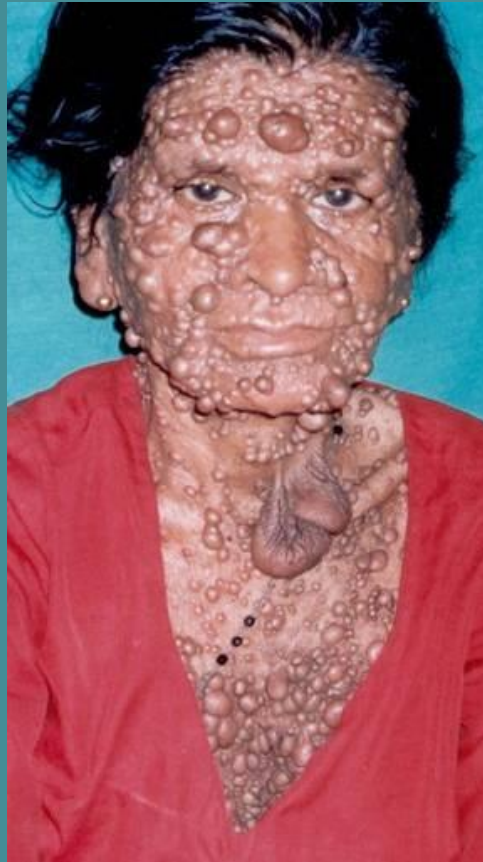

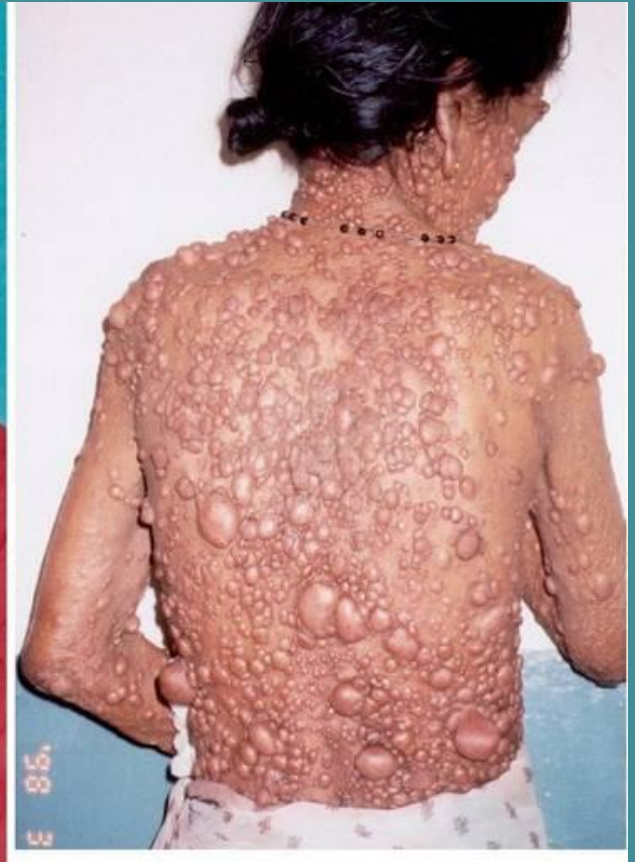

# Causality





## 1. Environmental factors

## 2. Modifier genes:

Epistasis is the phenomenon where the effects of one gene are modified by one or several other genes, which are sometimes called modifier genes. The gene whose phenotype is expressed is called epistatic, while the phenotype altered or suppressed is called hypostatic. Epistasis can be contrasted with dominance, which is an interaction between alleles at the same gene locus.

# Modifying Genes in the ABO Blood Group System



The best analyzed examples of modifying genes are offered by the ABO blood group systems. Occurrence of the ABH antigens in saliva (and other secretions) depends on the secretor gene *Se*.

Homozygotes *se/se* are nonsecretors;  
heterozygotes *Se/se* and homozygotes *Se/Se* are secretors.

Hence, *se* is a recessive suppressor gene.

Bhende et al. discovered a phenotype in 1952 which they called "**Bombay**". The erythrocytes were not agglutinated either by anti-A, anti-B or anti-H.



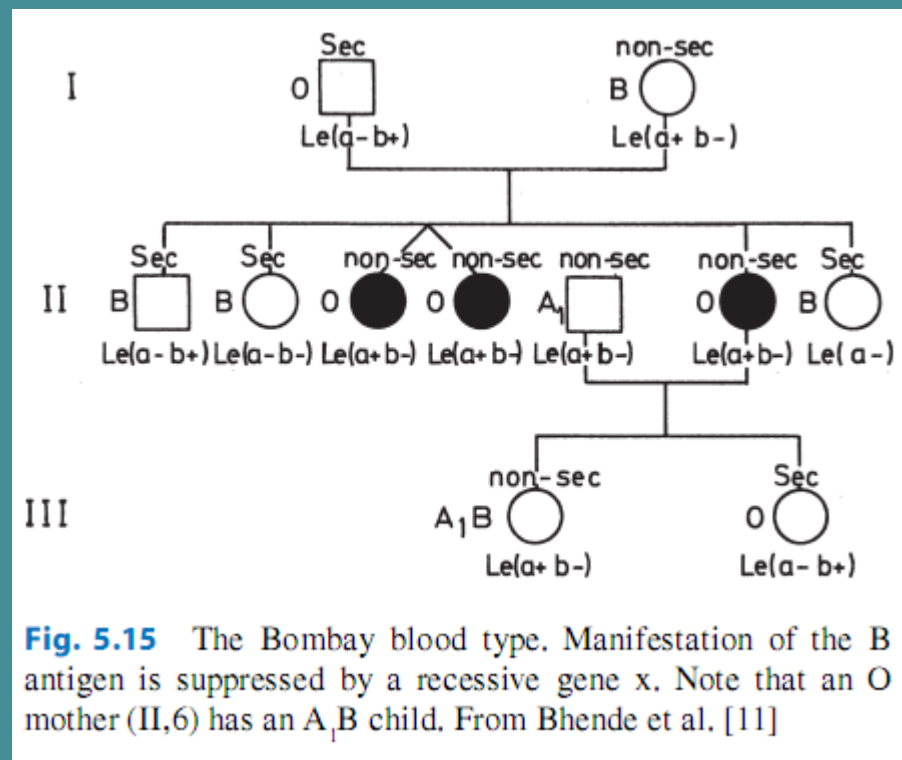

**Fig. 5.15** The Bombay blood type. Manifestation of the B antigen is suppressed by a recessive gene *x*. Note that an O mother (II,6) has an A<sub>1</sub>B child. From Bhende et al. [11]



# Holandric inheritance

- Y-linked
- Male to male inheritance





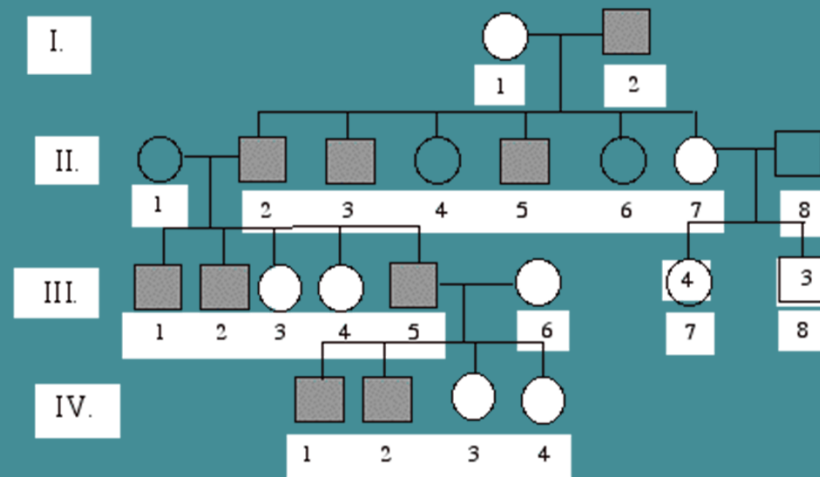

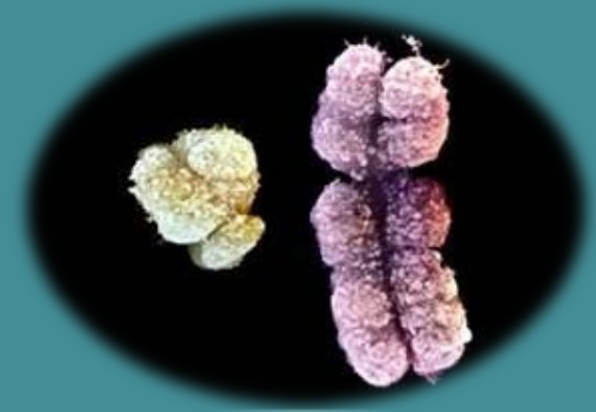

# Holandric trait



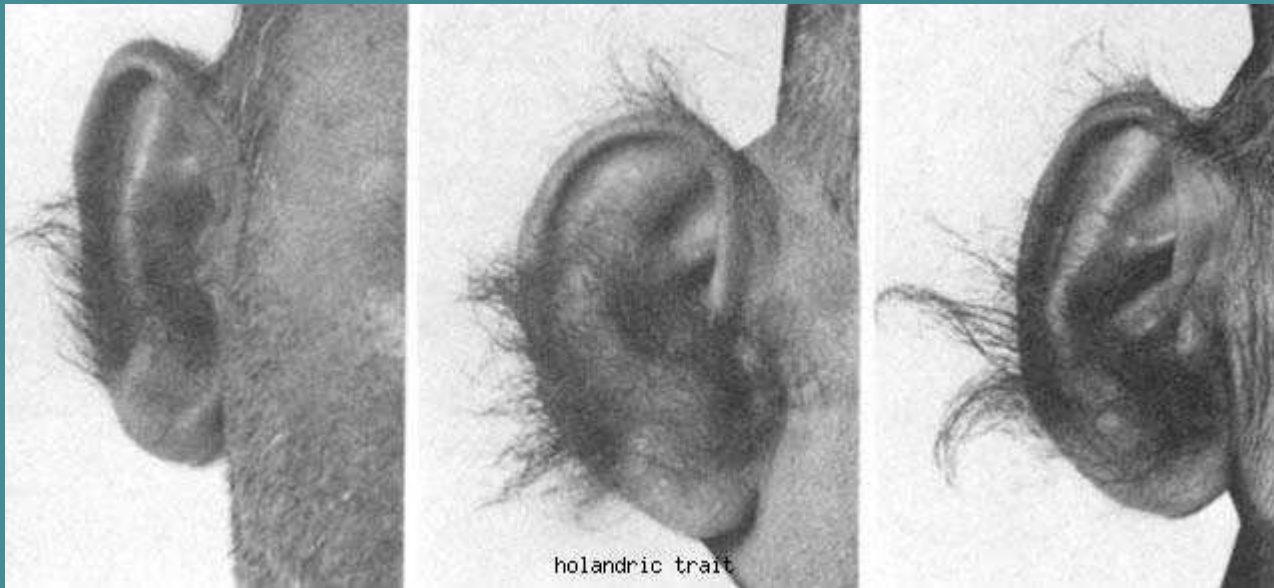

# Mitochondrial inheritance



- Maternal inheritance
- Cytoplasmic inheritance

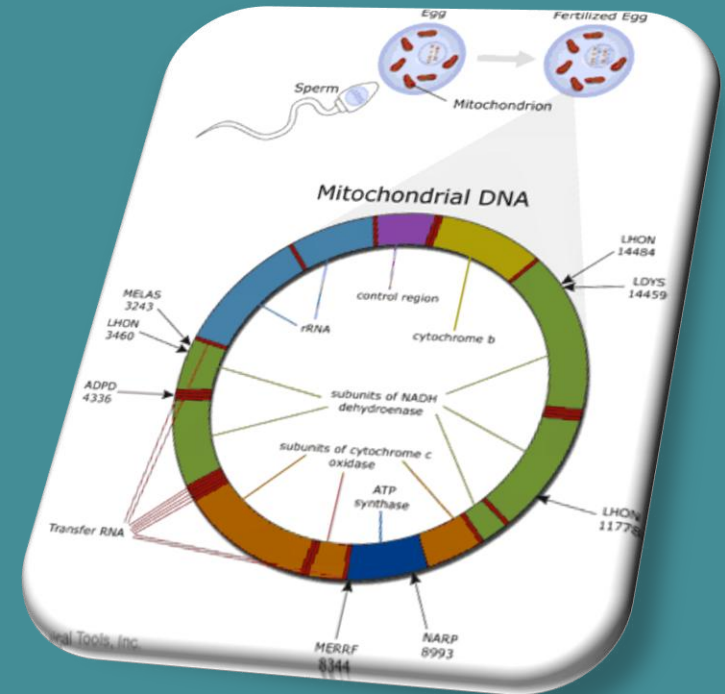

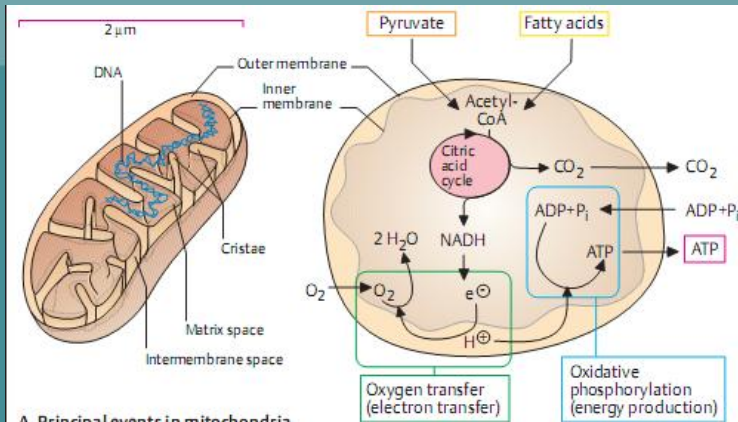

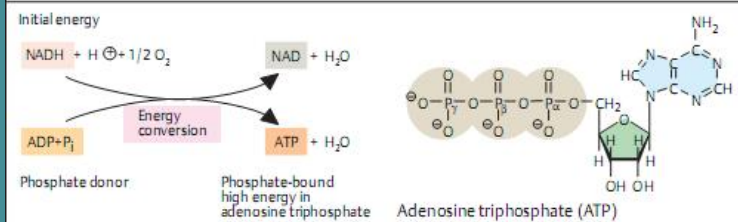

### B. Oxidative phosphorylation (OXPHOS) in mitochondria



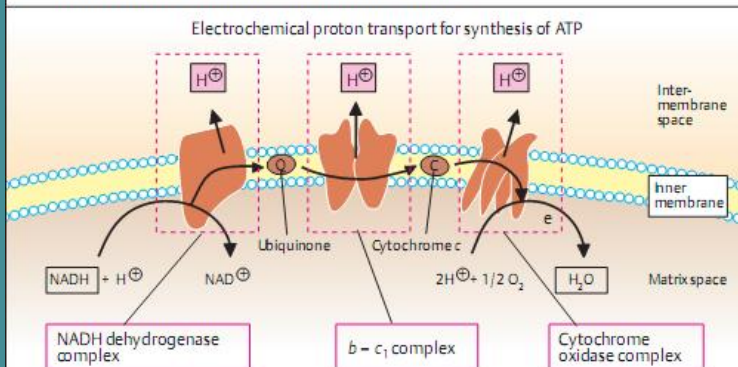

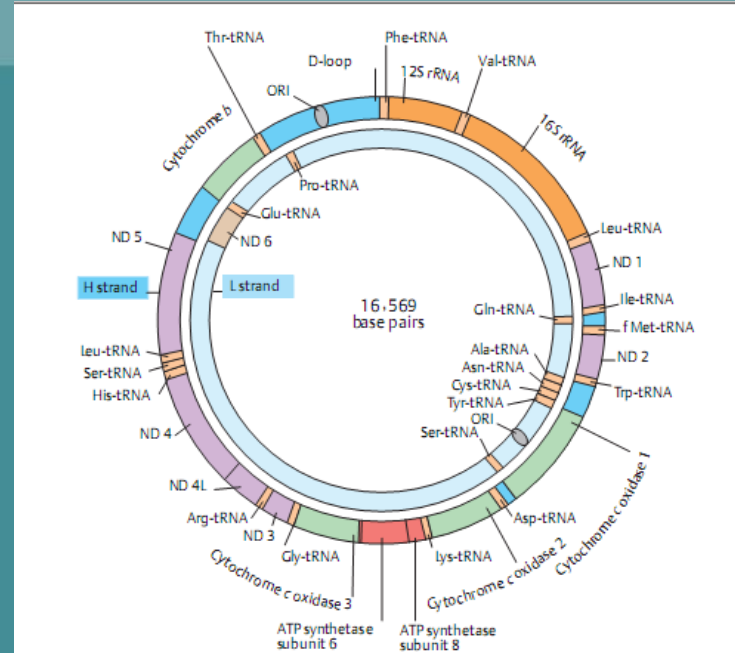

### A. Mitochondrial genes in man





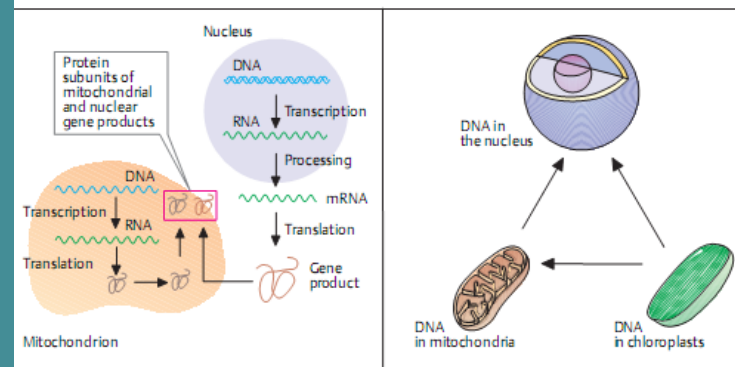

### Differences between the universal genetic code and mitochondrial codes

Codon	Universal code	Mitochondrial codes			
		Mammals	Invertebrates	Yeasts	Plants
UGA	Stop	Trp	Trp	Trp	Stop
AUA	Ile	Met	Met	Met	Ile
QUA	Leu	Leu	Leu	Thr	Leu
AGA/AGG	Arg	Stop	Ser	Arg	Arg

(Data from Alberts et al, 2002)



### Mitochondrial



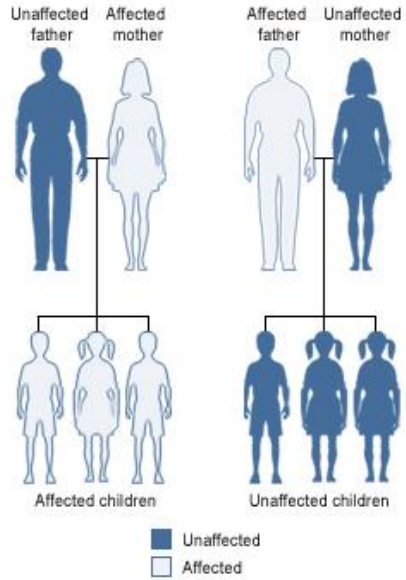

U.S. National Library of Medicine







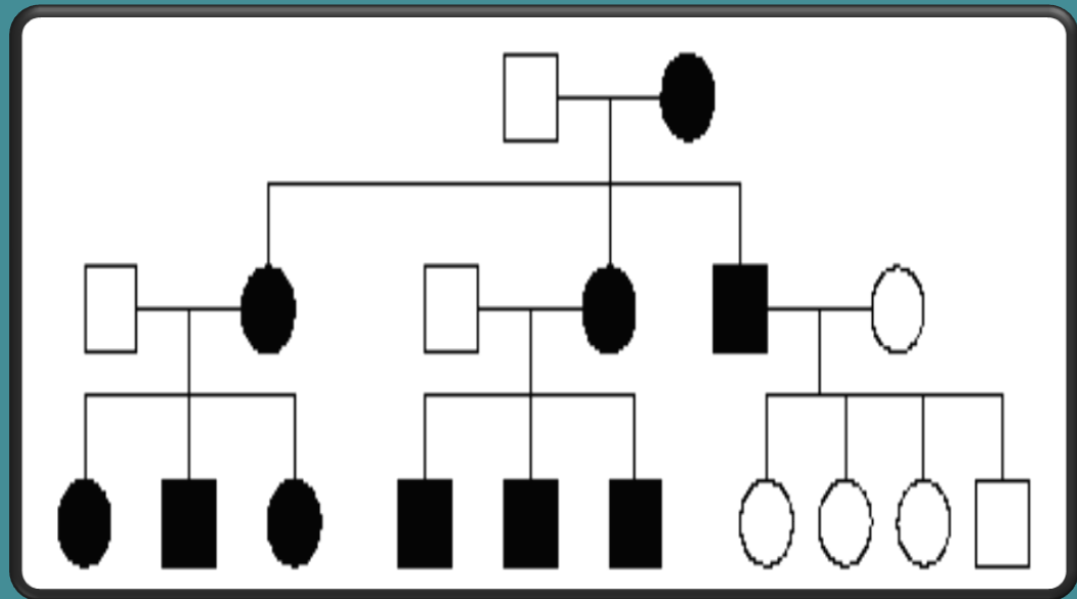



- Homoplasm
- Heteroplasm





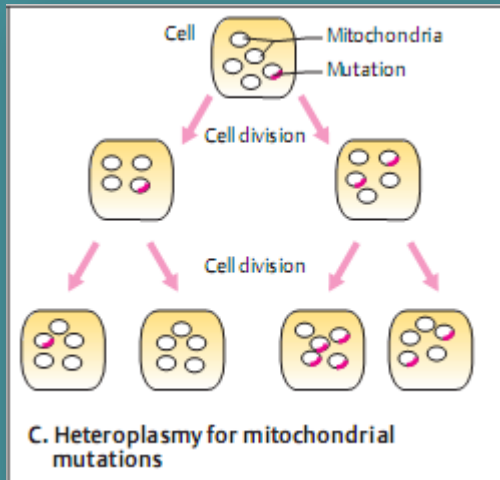

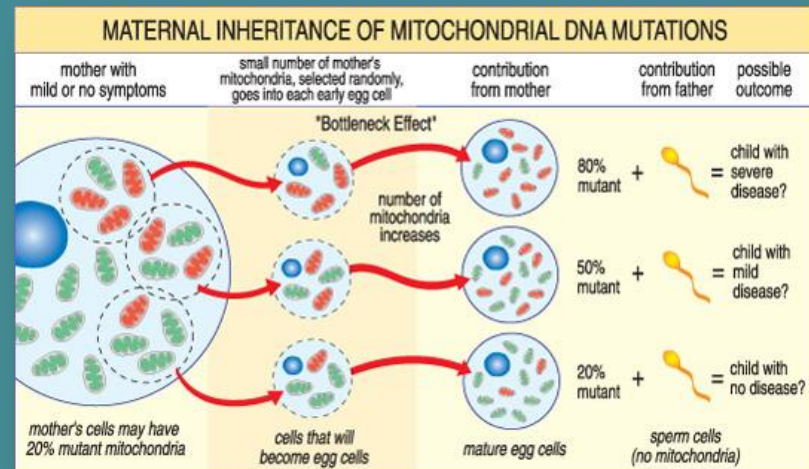

### Examples of diseases due to mutations or deletions in human mitochondrial DNA<sup>1)</sup>

MIM	Disease name	Abbreviation
538000	Kearns-Sayre syndrome (ophthalmoplegia, pigmentary retinal degeneration, cardiomyopathy)	KSS
538000	Leber hereditary optic atrophy	LHON
540000	Mitochondrial myopathy, encephalopathy, lactic acidosis	MELAS
546000	Myoclonus epilepsy with ragged red fibers in muscle	MERRF
551500	Neuropathy, ataxia, retinitis pigmentosa	NARP
608041	Mitochondrial neurogastrointestinal encephalopathy <sup>2)</sup>	MNGIE
557000	Reardon marrow-pancreas syndrome	PEAR
515000	Chloramphenicol-induced toxicity	
580000	Deafness, aminoglycoside-induced (mutation A1555 G)	
520000	Diabetes-deafness syndrome, maternally transmitted	

1.) Data from OMIM ([www.ncbi.nlm.nih.gov/OMIM/](http://www.ncbi.nlm.nih.gov/OMIM/)).

2.) This may be autosomal recessive.



- Sex-limited traits
- Sex-influenced traits





**Table 5.3** Number of OMIM Entries, 25 May 2009

	Autosomal	X-Linked	Y-Linked	Mitochondrial	Total
* Gene with known sequence	12,111	581	48	37	12,777
+ Gene with known sequence phenotype	347	25	0	0	372
# Phenotype description, molecular basis known	2,293	207	2	26	2,528
% Mendelian phenotype or locus, molecular basis unknown	1,598	141	5	0	1,744
Other, mainly phenotypes with suspected Mendelian basis	1,900	139	2	0	2,041
Total	18,249	1,093	57	63	19,462

# Uniparental disomy (UPD)



- In 1980 Eric Engel of the University of Geneva published a paper in which he discussed the possibility of having a chromosomal pair derived from only one parent. He termed this possibility “uniparental disomy” (UPD).



# Mechanisms of UPD





- **Trisomy rescue:** the loss of a chromosome from an initial trisomy
- **Gamete complementation:** a mechanism by which a nullisomic gamete meets a disomy gamete. This mechanism implies two errors, one in each sex
- **Rescue of a monosomy:** the duplication of a singly inherited chromosome





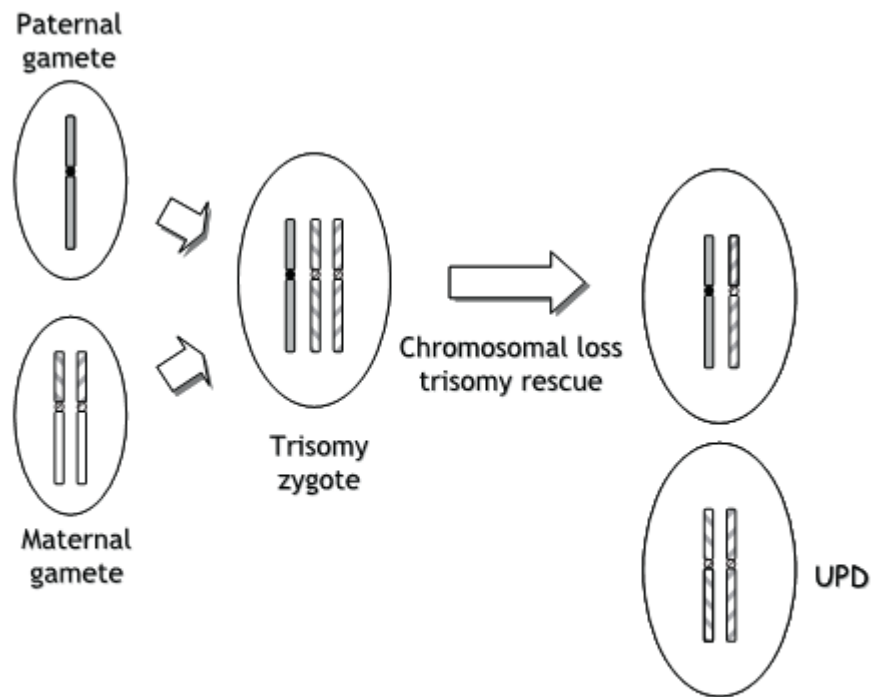

**Fig. 5.18** Schematic representation of the mechanism of UPD due to trisomy rescue





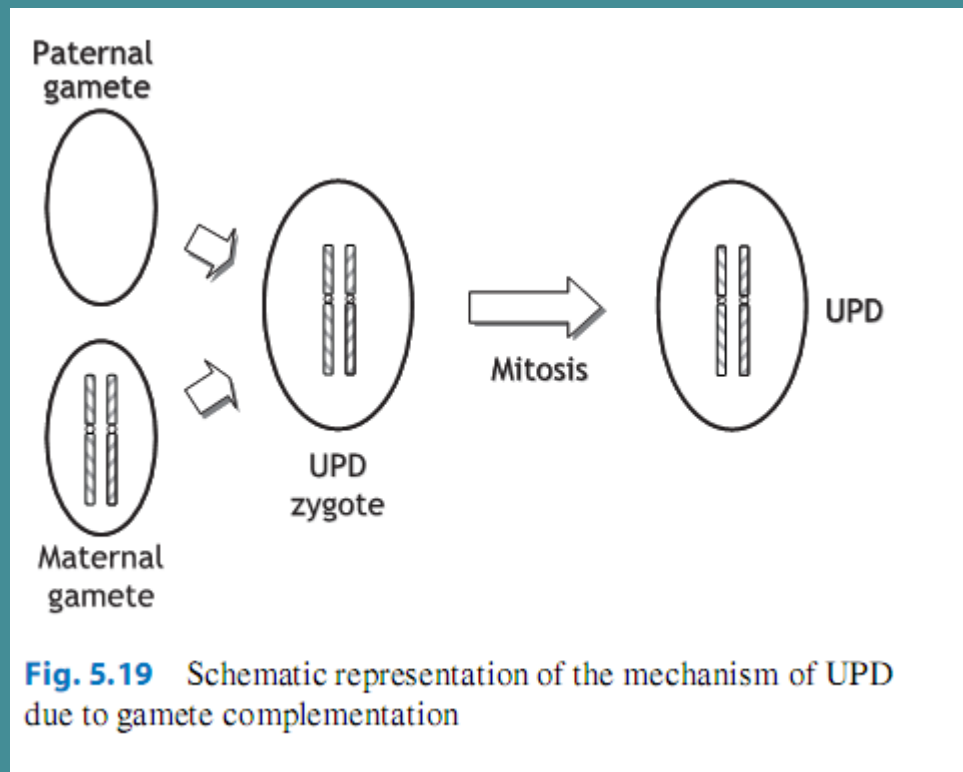

**Fig. 5.19** Schematic representation of the mechanism of UPD due to gamete complementation





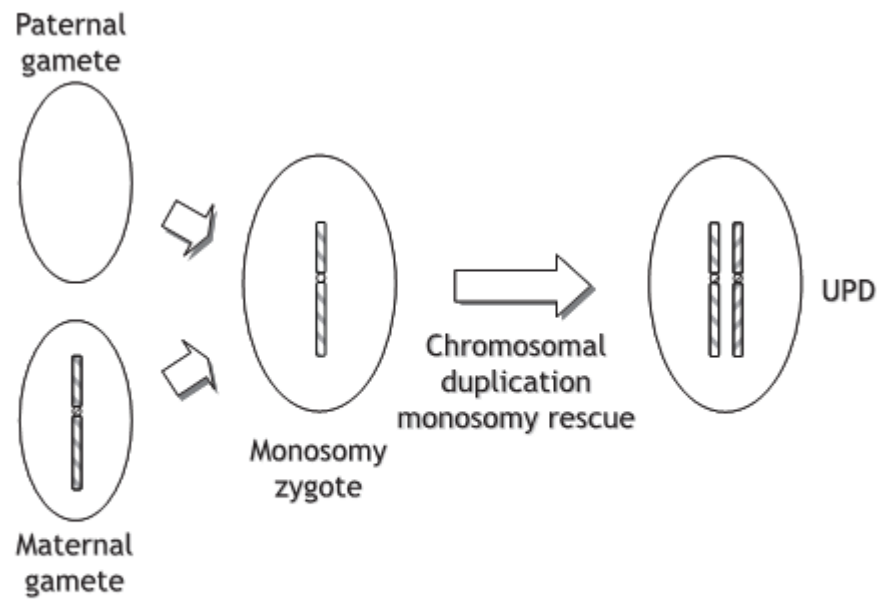

**Fig. 5.20** Schematic representation of the mechanism of UPD due to monosomy rescue

# Phenotypic Consequences of UPD



- **Duplication of autosomal recessive alleles:** In isodisomy, two copies of a mutant allele would result in the disease phenotype. In the originally described case of maternal UPD7, cystic fibrosis was due to two maternally derived copies of the Gly542Ter mutation of the CFTR genes (the mother in that case was a heterozygous carrier of this mutation).
- **Parental imprinting effects**



# Human Disorders Involving UPD



- (a) Prader-Willi syndrome (matUPD15);
- (b) Angelmann syndrome (patUPD15);
- (c) Beckwith-Wiedemann syndrome (patUPD11p15);
- (d) neonatal transient diabetes mellitus in patUPD6;
- (e) maternal and paternal UPD14 syndromes;
- (f) some cases of Russell-Silver syndrome (matUPD7).

# Genomic Imprinting



**Prader-Willi Syndrome (PWS)**

**Angelman Syndrome (AS)**





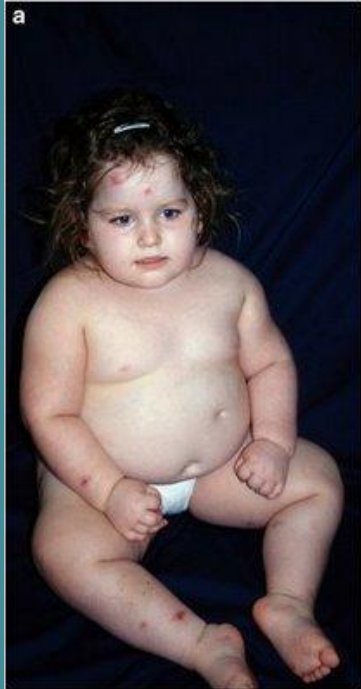

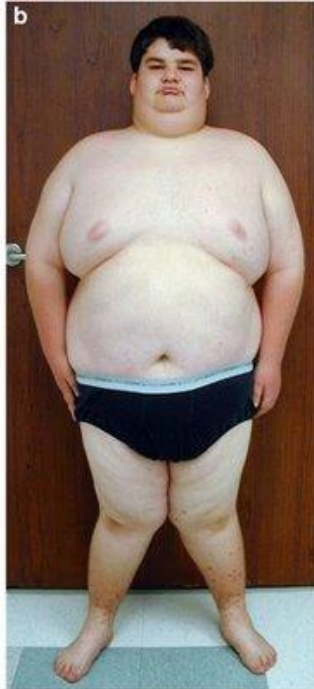

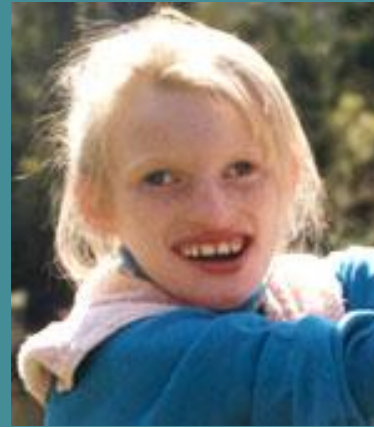

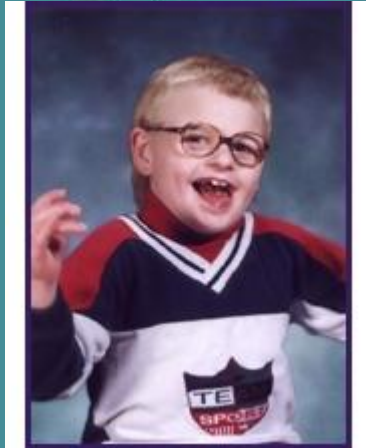

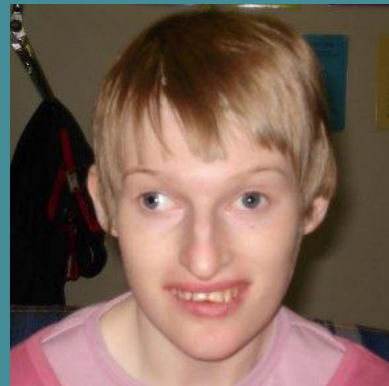

## Prader Willi syndrome



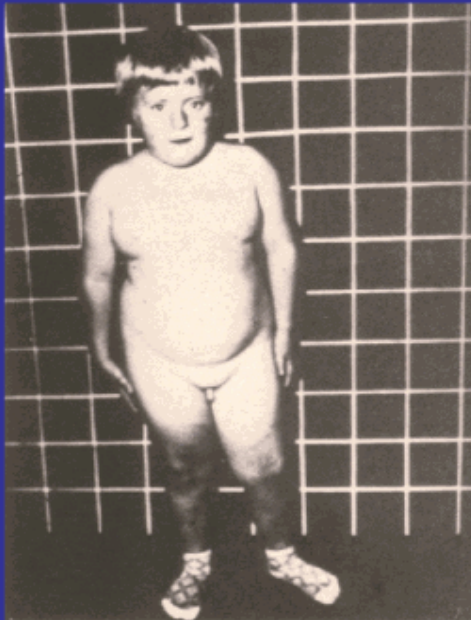

- first described in 1956
- neonatal hypotonia
- facial dysmorphism
- poor feeding
- mild to moderate developmental delay
- hypogonadism in male
- excessive eating



## Angelman (Happy puppet) syndrome



- first described in 1965
- mental retardation
- jerky, ataxic gait
- seizures
- absent speech
- excessive laughter /hand-flapping
- sleep disorders





197



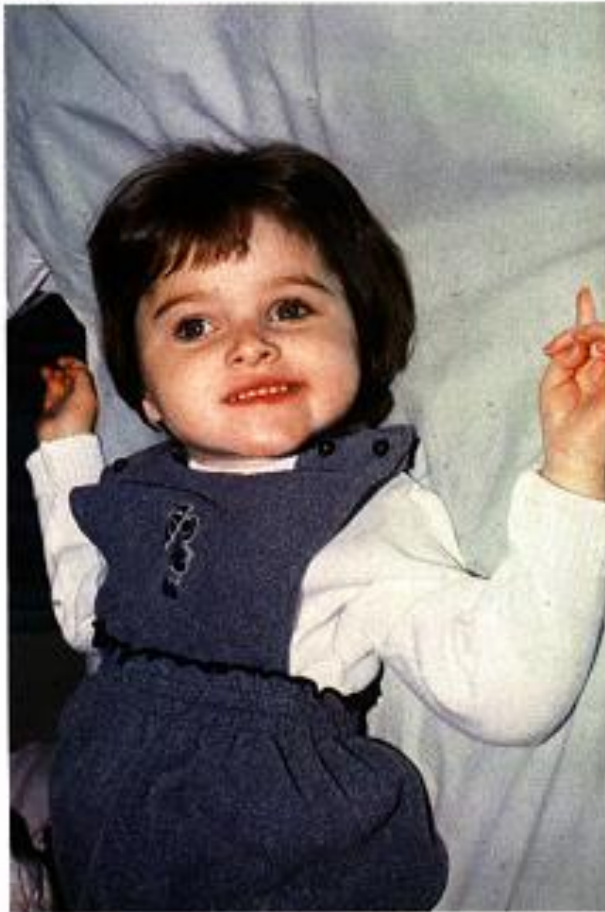

198



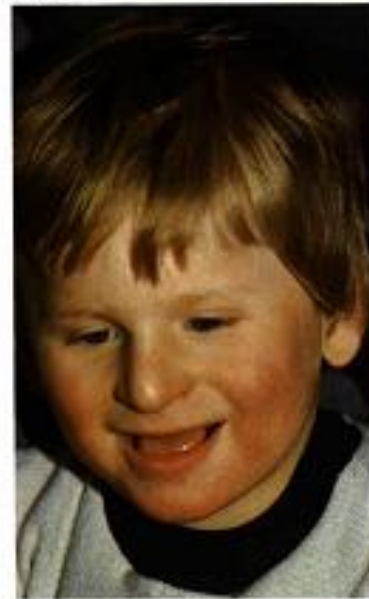

**197 and 198 Happy puppet syndrome (Angelman).**  
*Note:* Deep-set eyes, prominent jaw, happy appearance and characteristic posture of arms.

*Other features:* Hypotonia, mental retardation, optic atrophy or choroidal dystrophy and seizures. Characteristic jerky movements are reminiscent of a string puppet.

*Inheritance:* Most cases sporadic.



# PWS vs AS





- del 15 q11-13

del 15 P  $\Rightarrow$  PWS

del 15 M  $\Rightarrow$  AS

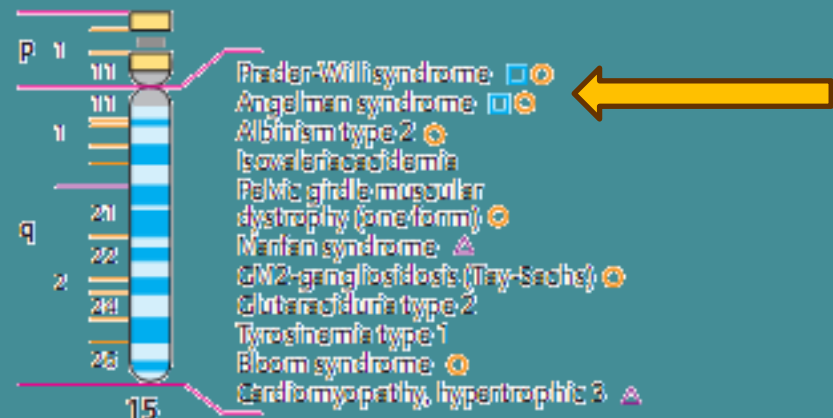

240



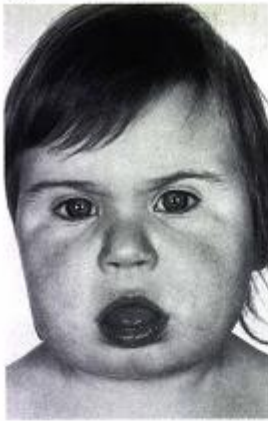

241



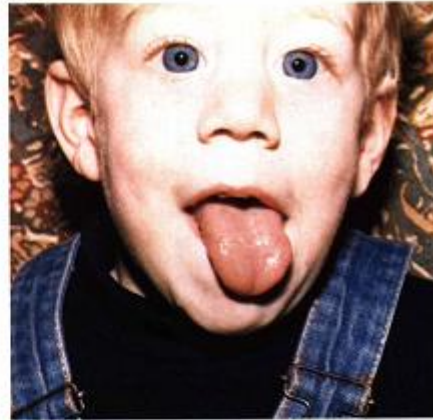

242



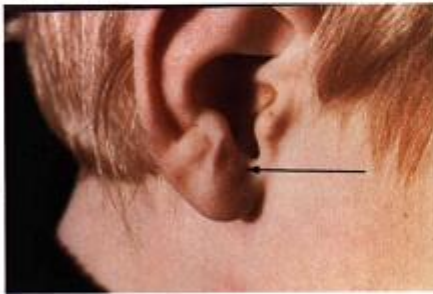

243



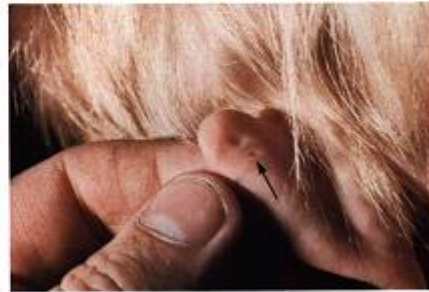

#### 240–243 Beckwith–Wiedemann syndrome.

*Note:* Large tongue with open mouth. Infra-orbital hypoplasia. Horizontal creases on the lobe (arrow) of the ear together with small, punched-out pits behind the helix (arrow).

*Other features:* Accelerated growth and osseous maturation, omphalocele, organomegaly, diaphragmatic eventration, pancreatic islet cell hyperplasia leading to hypoglycaemia.

*Inheritance:* Mostly sporadic, but occasional dominant pedigrees described.

