

Alkaptonuric ochronosis

Sir,

A 64-year-old woman was hospitalized for evaluation of a 25-year history of low back pain and discomfort in the knees. Physical examination revealed bluish-black pigmentations of the ear cartilage and antihelix, and dark pigmentation of the sclera on both eyes in the interpalpebral fissures [Figure 1]. Blue-black discoloration was visible on lateral aspect of the fingers and nailbeds [Figure 2]. Inflammatory markers, calcium, phosphorus, rheumatoid factor, and HLA-B27 were normal. On x-rays, sacroiliac joints were found to be normal, but the lumbar spine showed loss of lordosis, osteophytes, and wafer-like calcification of intervertebral discs [Figure 3]. The urine turned black on exposure to air or Benedict's reagent. Measurement of urinary organic acid levels showed a large quantity of homogentisic acid, which is consistent with ochronosis. The patient was treated symptomatically with analgesics and was given vitamin C and nitisinone. One year after the treatment, the patient only complained of mild back pain.

Alkaptonuria is an autosomal recessive disorder of metabolism caused by the deficiency of homogentisic acid oxidase (HGA) and resulting in accumulation of homogentisic acid in collagenous structures. The incidence of alkaptonuria was estimated at 1:250,000-1:1,000,000 live births.^[1] Alkaptonuria has three major features:

- a. Homogentisic aciduria;
- b. Ochronosis; and
- c. Arthritis, usually in the fourth decade of life.

The least expensive screening test to perform is the urine oxidation test, i.e., having it standing in light for a period of 24 h when suspicion has risen.^[2] No effective therapy is available for ochronosis. Dietary restriction of tyrosine and phenylalanine will reduce the excretion of HGA, although the clinical effect is limited.^[3] Pharmacologic treatment of alkaptonuria with oral administration of nitisinone has been proposed. Nitisinone inhibits 4-hydroxyphenylpyruvate dioxygenase, the enzyme that produces HGA.^[4] High dose of vitamin C decreases urinary benzoquinone acetic acid, a derivative of HGA, but it has no effect on HGA excretion. It has been hypothesized that high dose of ascorbic acid may prevent the deposition of ochronotic pigment, although it does not alter the basic metabolic defect.^[5]

Based on the findings of this clinical study, it is highly recommended that in the patients presented with spondylosis, associated with bluish-black pigmentation of connective tissue, performing urine oxidation test

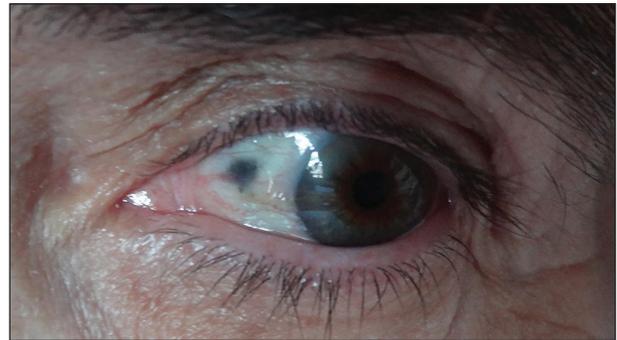

Figure 1: Dark pigmentation of the sclera on eye in the interpalpebral fissures



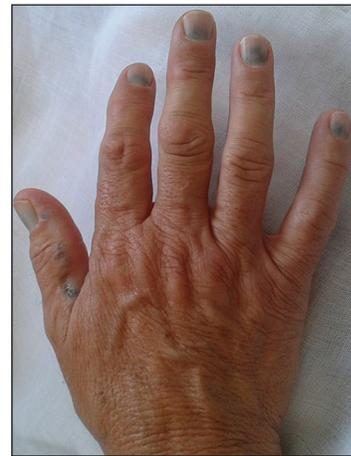

Figure 2: Blue-black discoloration was visible on lateral aspect of the fingers and nailbeds



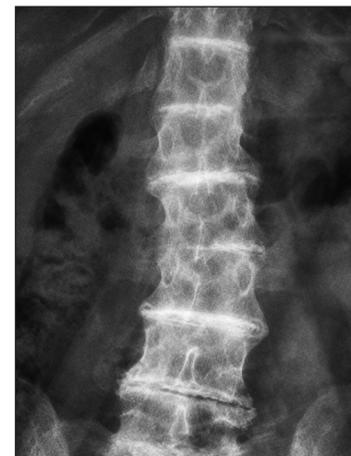

Figure 3: Lumbar x-ray showed osteophytes and wafer-like calcification of intervertebral discs

(standing in light for a period of 24 h) can probably reveal this metabolic disorder.

Financial support and sponsorship

Nil.

Conflicts of interest

There are no conflicts of interest.

Ahad Azami, Nasrollah Maleki¹

Department of Internal Medicine, Imam Khomeini Hospital, Ardabil University of Medical Sciences, Ardabil, ¹Department of Endocrinology, The Persian Gulf Tropical Medicine Research Center, Bushehr University of Medical Sciences, Bushehr, Iran

Address for correspondence: Dr. Nasrollah Maleki,
Department of Endocrinology, The Persian Gulf Tropical Medicine
Research Center, Bushehr University of Medical Sciences,
Bushehr, Iran.
E-mail: malekinasrollah@yahoo.com

REFERENCES

1. La Du BN. Alkaptonuria. In: Scriver CR, Beaudet AL, Sly WS, Valle D, Vogelstein B, editors. *The Metabolic and Molecular Bases of Inherited Disease*. 8th ed. New York, NY: McGraw-Hill; 2001. p. 2109-23.
2. Azami A, Maleki N, Tavosi Z. Alkaptonuric ochronosis: A clinical study from Ardabil, Iran. *Int J Rheum Dis* 2014;17:327-32.
3. Wolff JA, Barshop B, Nyhan WL, Leslie J, Seegmiller JE, Gruber H, *et al.* Effects of ascorbic acid in alkaptonuria: Alterations in benzoquinone acetic acid and an ontogenic effect in infancy. *Pediatr Res* 1989;26:140-4.
4. Anikster Y, Nyhan WL, Gahl WA. NTBC and alkaptonuria. *Am J Hum Genet* 1998;63:920-1.
5. Wolff JA, Barshop B, Nyhan WL, Leslie J, Seegmiller JE, Gruber H, *et al.* Effects of ascorbic acid in alkaptonuria: Alterations in benzoquinone acetic acid and an ontogenic effect in infancy. *Pediatr Res* 1989;26:140-4.

This is an open access article distributed under the terms of the Creative Commons Attribution-NonCommercial-ShareAlike 3.0 License, which allows others to remix, tweak, and build upon the work non-commercially, as long as the author is credited and the new creations are licensed under the identical terms.

| Access this article online | |
|----------------------------|--|
| Quick Response Code: | Website: www.jmsjournal.net |
| | DOI: **** |

How to cite this article: Azami A, Maleki N. Alkaptonuric ochronosis. *J Res Med Sci* 2015;20:1018-9.